

TNF-based isolated hepatic perfusion

Emily C. Bellavance¹, H. Richard Alexander, Jr.^{1,2}

¹Department of Surgery, University of Maryland Medical Center, Baltimore, MD 21201, ² The Marlene and Stewart Greenebaum Cancer Center, Baltimore, MD 21201

TABLE OF CONTENTS

1. Abstract
2. Introduction and scope of problem
3. Regional treatment and options for patients
4. Rationale for IHP
5. Rationale for TNF-based isolation perfusion
6. Technique of IHP
7. Toxicity of TNF-based IHP
8. Results of TNF-based IHP
 - 8.1. Colorectal cancer
 - 8.2. Ocular melanoma
 - 8.3. Neuroendocrine tumors
 - 8.4. Primary hepatic tumors
9. Conclusions
10. References

1. ABSTRACT

Unresectable primary and metastatic cancers confined to the liver often determine the prognosis for patients with primary hepatic cancers, colorectal cancer, ocular melanoma, and neuroendocrine tumors. Although many locoregional therapies have emerged as options for patients with unresectable liver malignancies, these treatments frequently have limited clinical benefit. Isolated hepatic perfusion (IHP) has emerged as a regional therapy effective in inducing tumor regression in isolated liver metastases from multiple histologies. Tumor necrosis factor alpha (TNF) is a biologic agent well suited to isolated therapy because of its single-dose efficacy, synergistic effect with hyperthermia, and effects on tumor neovasculature. When combined with chemotherapeutic agents in IHP, TNF may improve response rates in patients with hepatic metastases of some histologies. However, there are additional toxicities associated with the administration of TNF and further studies are needed to determine whether TNF confers a clinical advantage in IHP.

2. INTRODUCTION AND SCOPE OF THE PROBLEM

The development of effective treatment options for patients with unresectable primary and metastatic cancers confined to the liver is a high clinical research priority. In addition to primary hepatic tumors such as hepatocellular carcinoma (HCC) and cholangiocarcinoma, the liver is a common site of metastases for colorectal carcinoma (CRC), ocular melanoma (OM), and neuroendocrine tumors (NET) of the midgut and pancreas. Despite improvements in patient outcome with hepatic resection in the treatment of metastatic and primary disease (1), its application is still limited by the overall condition of the patient, anatomic constraints based on the number or size of tumors, and the need to preserve an adequate remnant of functioning liver parenchyma. Several types of regional or hepatic-directed therapies for unresectable hepatic metastases are in clinical use; however, none have sufficient efficacy to be considered standard of care. Isolated hepatic perfusion (IHP) is a treatment technique

TNF-based isolated hepatic perfusion

designed to deliver hepatic-directed in patients with unresectable liver metastases. Hyperthermia and melphalan or other chemotherapeutics have been the most commonly administered agents during IHP. Tumor necrosis factor alpha (TNF), a biological agent with potent effects on tumor vasculature, has been used in isolation perfusion of the limb or liver; however, its role in IHP has not been clearly defined.

The need for more effective liver-directed regional therapies is highlighted by the fact that current treatment standards for primary or metastatic lesions confined to the liver frequently have limited clinical benefit. HCC is one of the most common cancers worldwide; most patients present with unresectable disease at the time of diagnosis and have a 3-year survival of less than 10% in advanced disease if left untreated (2,3). Combination chemotherapy has not been shown to confer a survival benefit (4-7). Similarly, cholangiocarcinoma is often unresectable at the time of diagnosis (8) and these patients rarely live beyond a year (9). Chemotherapy and radiation therapy have not been shown to prolong survival in these patients.

Colorectal cancer is the second leading cause of cancer deaths in North America. It is estimated that 153,000 new cases were diagnosed in 2006 (10). Of these patients, approximately 25% have synchronous liver metastases and 20-25% will develop metachronous liver tumors (11). Within the last 10 years, chemotherapeutic agents have been developed such as irinotecan, oxaliplatin, capecitabine, cetuximab, and bevacizumab. When these agents are combined with 5-fluorouracil and leucovorin, median survival has improved to up to 20 months (12, 13, 14). Despite these advances, most patients will experience disease progression within one year of treatment.

Ocular melanoma (OM) and neuroendocrine tumors (NETs) commonly metastasize to the liver as the sole or clinically dominant site of disease progression. As many as 40% of patients with OM will be initially diagnosed with liver metastases (15). While the 5-year survival for OM overall is 50-70%, patients with liver metastases have a median survival of 2-7 months despite aggressive therapy (16). Due to the multifocal distribution of OM liver metastases, surgical resection is usually not feasible (17). No therapies have been shown to meaningfully alter the natural history of the disease (18, 19). NETs with metastases to the liver are characterized by an indolent course; however, patients may suffer from debilitating symptoms associated with the hormone production of pancreatic NETs or serotonin production from midgut carcinoid tumors. Medical management of symptomatic NETs with a somatostatin analogue successfully controls symptoms early in the course of the disease. However with time tumors will become resistant to anti-secretory therapy necessitating further intervention (20). Over 90% of liver metastases from NETs are multifocal, potentially precluding resection (21).

Together these facts highlight the need for more effective therapies for patients with primary or metastatic

cancers confined to liver. The use of IHP with tumor necrosis factor will be presented below.

3. REGIONAL TREATMENT OPTIONS FOR PATIENTS WITH UNRESECTABLE HEPATIC MALIGNANCIES

Locoregional therapies such as radiofrequency ablation (RFA) and transarterial chemoembolization (TACE) have emerged as options for patients with unresectable liver malignancies. However, these treatments are limited by tumor size and number or diminished hepatic reserve. The presence of micrometastases is also not addressed at the time of treatment. The efficacy of RFA in HCC and CRC is limited by tumor size and is best suited for singular small metastases (3, 22-25). Similarly, TACE is most effective in HCC in tumors without vascular invasion and in patients with preserved hepatic function (26). TACE or RFA in combination with surgery has been shown to increase the 5-year survival of metastatic NETs, however, patients with > 50% of liver involvement did not benefit (27).

Regional chemotherapies for hepatic metastases include both hepatic arterial infusion (HAI) and IHP. The benefit of infusion therapy is the ability to limit unnecessary systemic drug toxicity while intensifying drug delivery to the affected organ. Chemotherapy can be targeted to tumor cells in HAI because of the unique anatomy of the liver, in which the parenchyma is perfused mainly by the portal vein while the tumor is primarily perfused by the hepatic artery (28). When agents are used with high first-pass hepatic extractions, high concentrations of the drug can be achieved in the liver while maintaining low systemic levels. In drugs with a dose-response curve this can be especially beneficial by enabling the use of higher doses than those tolerated in systemic therapy (29).

4. RATIONALE FOR IHP

IHP was first used reported in 1960 by Ausman and Aust; they treated 5 patients with nitrogen mustard using this technique. Response in one patient with a functioning carcinoid was demonstrated by decreased levels of serotonin post-treatment, although the levels eventually returned to their preoperative range. Two patients were palliated for 6 months and one patient died of perioperative complications (30). Since that report there have been refinements in IHP using a variety of cytostatic agents that have resulted in acceptable mortality and morbidity rates when performed in specialized centers. Because IHP involves a major operative procedure, ideal perfusion agents should be effective with a single administration. TNF is one such agent, with demonstrated anti-tumor activity after a single dose in murine models (31).

The technique of IHP results in a complete separation of the blood flow through a cancer-burdened organ from the systemic circulation resulting in eliminated or significantly limited systemic toxicity from the perfusion agents. IHP employs an oxygenated extra-corporeal

perfusion circuit analogous to that used in cardiac procedures. The tolerance of the perfused normal tissues to the agents being administered becomes the dose-limiting factor in treatment. Isolation perfusion of the liver allows one to use chemotherapeutics or biological agents that do not necessarily have a high first-pass extraction because they are continuously perfused through the liver with a recirculating circuit (32). One of the main advantages of IHP is its use in patients with extensive hepatic metastases. Partial responses have been reported in patients with greater than 50% of hepatic replacement (33-35). IHP allows one to apply clinically relevant levels of hyperthermia, which has independent cytotoxic actions on tumor cells (36) and has been shown to enhance the effects of chemotherapy and biologic agents (37, 38).

5. RATIONALE FOR TNF IN ISOLATION PERFUSION

TNF is now recognized as a multifunctional cytokine involved in apoptosis, the transduction of cell survival signals, inflammation, and immunity. The anti-tumor activity of TNF may have had its origins as one of the mediators of Coley's toxins that were used for the treatment of patients with cancer in the late 1890s and early 20th century. At that time, an American surgeon, William Coley, and a German physician, F. Fehleisen, began to independently investigate the apparent link between tumor regression and concomitant bacterial infection. Coley used a mixture of *Streptococcus pyogenes* and *Serratia marcescens*, known as Coley's toxins, on patients with unresectable tumors. These toxins emerged as the only form of systemic cancer therapy in the early 1900's (39). Anti-tumor activity was documented sporadically and was associated with the development of severe systemic inflammatory manifestations such as fever, chills, and tachycardia all reminiscent of the systemic toxicities of recombinant TNF (36).

The investigation of the tumoricidal effects of bacteria continued and in 1943, when Shear *et al* reported the isolation of bacterial lipopolysaccharide (LPS) and subsequently demonstrated LPS-induced hemorrhagic necrosis of tumors in murine models (40, 41). O'Malley and colleagues identified an endogenous factor produced in the serum of LPS-treated animals that induced hemorrhagic tumor necrosis and this substance was further characterized and named tumor necrosis factor in 1975 by Carswell and Old (31, 42). They demonstrated that a circulating factor in serum from LPS treated mice could produce necrosis in transplanted tumors as effectively as LPS. When recombinant TNF became available in 1985 several studies demonstrated marked anti-tumor effects of TNF in murine models (31). However, subsequent phase I and phase II trials of systemic TNF in humans demonstrated only rare and transient partial responses (43). Humans proved to be exceedingly sensitive to the toxic effects of systemically administered TNF; the maximum tolerated doses of TNF were 10-15 times lower than those used to produce tumor necrosis in murine models (44-47).

In light of TNF's dose-limiting toxicity with systemic administration, its marked tumoricidal effects in animal studies, and its efficacy with single dose administration in animal models, it appeared to be particularly well suited for administration via isolation perfusion. The first report of TNF in isolation perfusion was by Lienard and Lejueune in 1992. Twenty-three patients with metastatic melanoma and unresectable sarcoma were treated with interferon-gamma, TNF, and melphalan via isolated limb perfusion (ILP) with a complete response rate of 89% (48). Subsequent multicenter clinical trials demonstrated the efficacy of TNF-based ILP in the treatment of unresectable extremity sarcoma with a limb salvage rate of 74-87% (49). However, in later studies, the addition of TNF to melphalan in ILP for metastatic melanoma did not appear to affect overall response rates (50).

Several observations related to TNF were made in various clinical studies of ILP. When used as a single agent, TNF does not appear to have any meaningful anti-tumor activity (51, 52). However, when used with chemotherapeutics, most commonly melphalan, TNF was associated with anti-tumor activity against a broad range of tumor histologies and its principal target appeared to be the tumor-associated neovasculature (Figure 1). It is now appreciated that TNF initially augments the permeability of tumor neovasculature which promotes the selective accumulation of cytotoxic agents in the tumor interstitium; subsequently it causes a coagulative obliteration of the same tissues (53). Laboratory data have demonstrated that TNF increases vascular permeability in tumors in animal models (54) and has been shown to alter vascular endothelial cell integrity (55-58). The effects of TNF on vascular permeability may account for the increased tumor concentrations of chemotherapeutics in TNF-based isolated perfusion (59). TNF causes coagulation and central necrosis of murine tumors (31) and has been shown to increase the expression of tissue factor by endothelial cells (60-62). The effects of TNF on coagulation and vascular permeability may be synergistic as evidenced by the augmentation of TNF induced endothelial cell permeability by tissue factor *in vitro* (63). The advantages and disadvantages of TNF-based isolated hepatic perfusion are summarized in Table 1.

6. TECHNIQUE OF IHP

Because TNF alone is not clinically effective in isolated perfusion, it has been most commonly used with melphalan in IHP. The dose limiting toxicity of TNF when used with melphalan in IHP is coagulopathy and the maximum tolerated dose has been determined in Phase I trials as 1 mg. The maximum safe tolerated dose of melphalan with TNF is 1.5mg/kg. Higher doses of melphalan result in severe hepatic veno-occlusive disease (36, 64).

Preparation for IHP includes assessment of patient eligibility, preoperative imaging, and adequate intra-operative monitoring. Patients undergoing IHP should have isolated unresectable hepatic metastases, an

TNF-based isolated hepatic perfusion

Table 1. Advantages and Disadvantages of TNF-Based Isolated Hepatic Perfusion

Treatment	Advantages	Disadvantages
TNF	Augments delivery and retention of chemotherapeutic agents Synergistic effect when used with hyperthermia Efficacy with single dose administration	Systemic release of inflammatory cytokines Transient hepatotoxicity Not clinically effective when used alone
Isolated Hepatic Perfusion	High-dose therapy limited by hepatic not systemic toxicity Avoids first pass extraction of liver – broadening range of potential perfusion drugs Clinically effective in cases of large tumor burden > 50% Potential to treat micrometastases Hyperthermic administration of perfusate	Morbidity of extensive surgical procedure Limited ability to repeat treatment

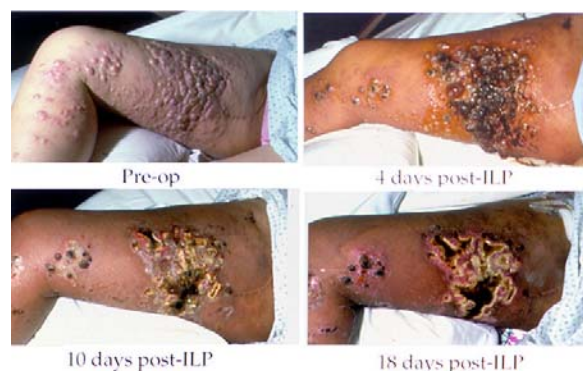

Figure 1. Photographs of a female patient with an eccrine gland adenocarcinoma of the heel and extensive in-transit metastases refractory to chemotherapy. She was treated with ILP using TNF and melphalan. Note the eschar formation over the tumor post-operatively, with sparing of adjacent normal skin, which is a characteristic TNF effect.

ECOG performance less than or equal to 2 and normal hepatic synthetic function. Cirrhosis and portal hypertension should be excluded preoperatively as well as cardiac and pulmonary disease that would preclude a patient from safely undergoing a major operation. The vascular anatomy of the liver is evaluated by MRA to plan for cannula placement in the event of aberrant anatomy. Patients who have undergone prior HAI treatments may require a formal angiogram to assess the arterial vascular anatomy.

The technique of IHP includes the following steps: abdominal exploration, mobilization of the liver, systemic anticoagulation, establishment of IVC to axillary veno-venous bypass, establishment of a hepatic extra-corporeal vascular perfusion circuit and, after treatment, hepatic parenchyma flush and decannulation with repair of vascular structures (Figure 2). A wide operative field is prepared to include the chest, axillae, abdomen, and upper thighs. Initially a limited subcostal incision is made; if extra-hepatic disease is found, particularly evidence of

peritoneal dissemination or extensive lymphadenopathy, the procedure should be aborted. Resectable portal lymphadenopathy is not a contraindication to proceed and is resected in the course of preparing the porta hepatis for IHP. The liver is also assessed at this time to determine whether it can be mobilized safely and sufficiently to ensure complete isolation. The incision is then extended to a bilateral subcostal incision with extension to the xyphoid if necessary.

The liver is mobilized by dividing its diaphragmatic attachments bilaterally. It is reflected medially to expose the retro-hepatic inferior vena cava from the renal veins to the diaphragm. In order to prevent leak of perfusate, all retroperitoneal venous tributaries including the right adrenal vein and large phrenic veins must be identified and ligated. A cholecystectomy is performed to prevent post-perfusion chemical cholecystitis. The peri-portal vessels are dissected and isolated for cannulation. The right gastric artery and small arterial branches of the hepatic artery are ligated and divided. The gastroduodenal artery (GDA) is prepared as the cannulation site for perfusate inflow. The portal vein and common bile duct are dissected of lymph node bearing tissue to ensure no leak of perfusate through the adjacent fibrofatty tissues. Then, the axillary vein and saphenous veins are isolated in preparation of veno-venous bypass. A bolus of heparin is given to attain systemic anticoagulation and allowed to circulate for approximately 3-5 minutes before cannulation. Heparin should be re-administered at regular time intervals to maintain systemic anticoagulation throughout the perfusion.

Veno-venous bypass is established first in the following manner. Cannulae are advanced in to the saphenous vein terminating in the infrarenal IVC and into the axillary vein terminating in the central chest. The cannulae are secured with Rumel tourniquets and are connected to a bypass circuit powered by a centrifugal pump. The suprarenal IVC below the liver is then clamped to shunt the infra-hepatic IVC venous flow. To establish the perfusion circuit, a venous outflow cannula is positioned in the retrohepatic IVC through a venotomy just below the liver with the tip positioned adjacent to the orifices of the hepatic veins but no higher. The GDA is then opened and the arterial inflow cannula is positioned with the tip remaining in the GDA near the orifice of the proper hepatic artery. The position of the IVC outflow cannula is important so that when the vascular occluding clamp on the supra-hepatic IVC is placed it will not include the catheter tip. The placement of the arterial cannula is important so that the catheter tip or pressure from inflow of the perfusate will not cause an injury to the intima of the proper hepatic artery.

Once the cannulae are positioned, the common hepatic artery is occluded proximal to the GDA, the portal vein is occluded, and a final vascular cross clamp is placed on the supra-hepatic IVC. In the past, portal venous blood flow was routinely shunted with the IVC blood flow; however, this has been abandoned to simplify the

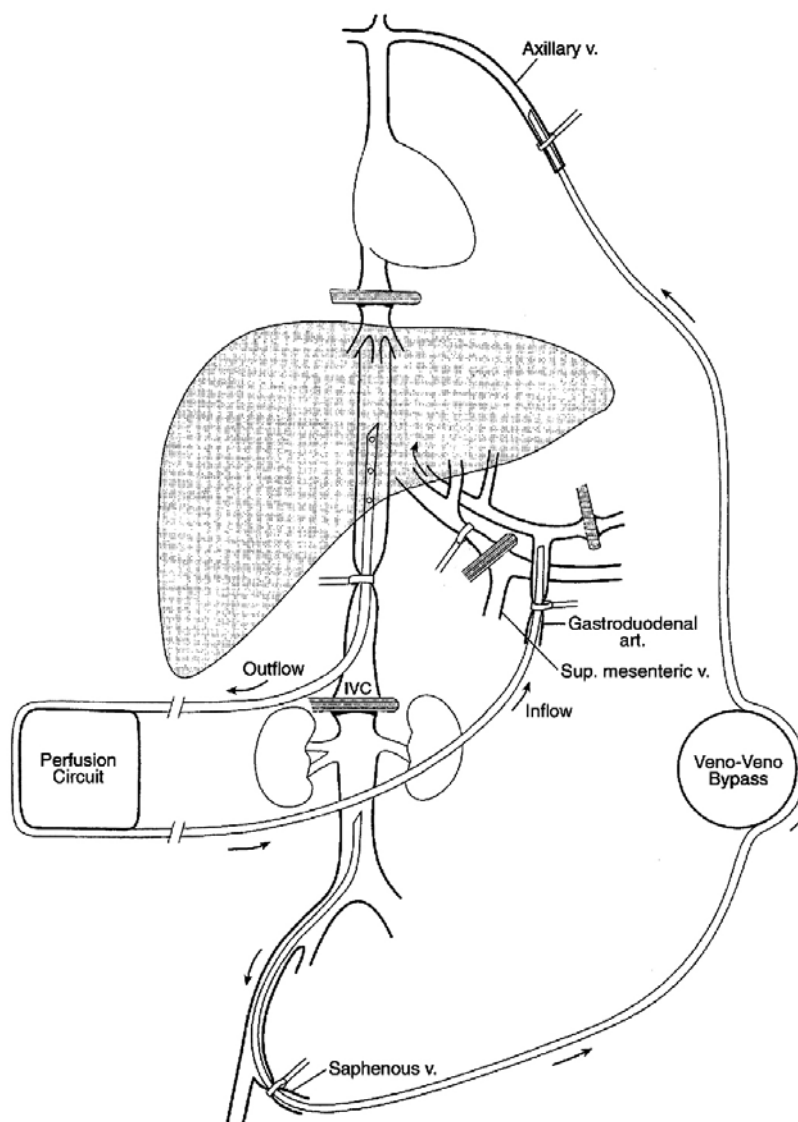

Figure 2. Schematic illustration of the IHP perfusion circuit. The arterial inflow is via the gastroduodenal artery and venous outflow is collected from a cannula positioned in an isolated segment of retro-hepatic vena cava. The inflow and outflow cannulae are connected to a perfusion circuit, shown on the patient's right. The veno-venous bypass circuit, depicted on the patient's left, shunts inferior vena cava blood flow back to the systemic circulation during therapy.

procedure and has not been associated with hemodynamic instability during the IHP.

If present, a replaced right hepatic artery may be cannulated and incorporated into the inflow line of the perfusion circuit via a Y-connector; an accessory left hepatic artery can be simply occluded during the procedure. The temperature of the liver parenchyma is monitored via perhepatically inserted probes in the left and right lobes of the liver. At this point, the vasculature of the liver is completely isolated and perfusion can begin; prompt and uniform heating of the liver parenchyma is usually observed and indicates adequate flow through both hepatic lobes (Figure 3).

The perfusion circuit is similar to that used in cardiac bypass procedures and consists of a roller pump, membrane oxygenator and heat exchanger. The 1 liter of perfusate is comprised of packed red blood cells and a balanced salt solution. The pH of the perfusate is monitored throughout the procedure and maintained above 7.2, with addition of sodium bicarbonate. Once stable perfusion parameters are achieved the liver is perfused for 60 minutes (Table 2). Intraoperative leak monitoring can be used as described; a gamma detection camera used to determine counts per minute (CPM) is placed over the centrifugal pump housing which holds a reservoir of systemic blood. Human serum albumin radio labeled with I-131 at a dose of 10-20 mCi is injected through a central vein and a baseline

Table 2. Typical Perfusion Parameters Used During IHP

Perfusion Parameter	Measure
Duration	1 hour
Hepatic tissue temperature	39.5-40° C
Flow rate	600-1200 ml/min
Arterial line pressure	110-200 mmHg
Veno-venous bypass	1.8-2.0 l/min
Flow perfusate volume	1 liter

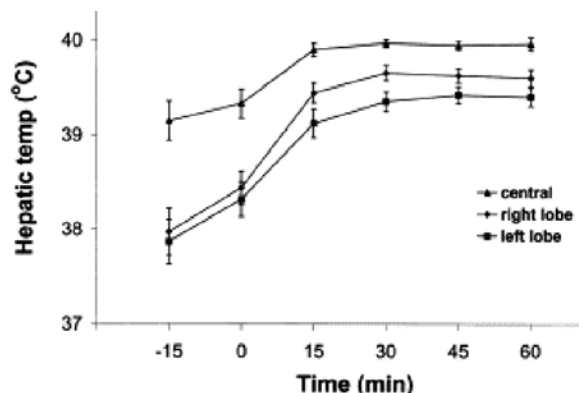**Figure 3.** Prompt tissue hyperthermia is routinely achieved during isolated hepatic perfusion. The temperatures measured peripherally in the right and left lobes are slightly lower than the central hepatic temperature, determined by a thermister probe positioned in the portal vein.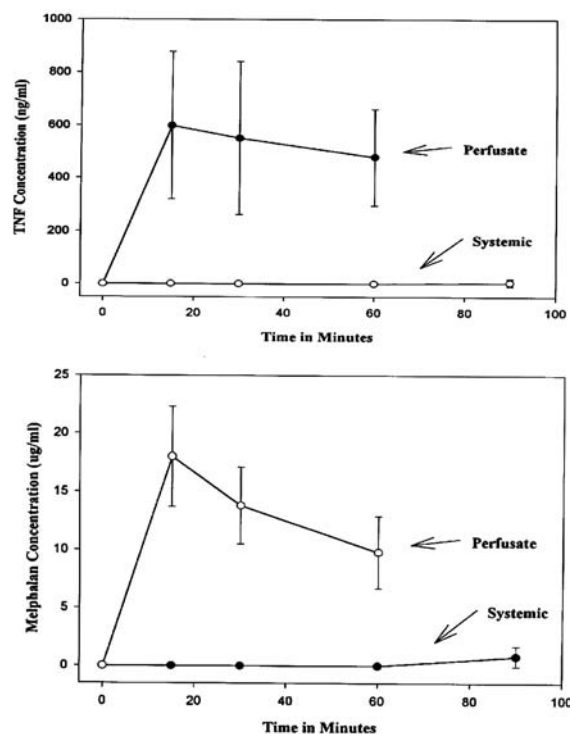**Figure 4.** Systemic and perfusate levels of TNF and melphalan during IHP. Measurements were obtained from samples taken at 0, 15, 30, 60, and 90 minutes after the start of perfusion. Peak perfusate concentrations of TNF and melphalan are observed within the first 15 minutes and levels are largely sustained during the 60 minutes of perfusion. Serum levels are undetectable for TNF and melphalan during perfusion.

CPM is determined. After a stable CPM is established, a 10-fold dose of the I-131 human serum albumin is injected into the perfusion circuit. Any increase in CPM represents a leak of perfusate into the systemic circulation and leak rates as small as 1% can be detected (65). Some centers have abandoned leak-monitoring for IHP after consistent experience with leak-free procedures (32). Pharmacokinetic data show that melphalan and TNF can be effectively confined to the IHP circuit (Figure 4). At the completion of perfusion, the liver is flushed through the GDA with crystalloid and then colloid. The cannulae are removed sequentially in order to reestablish flow first through the hepatic artery and the IVC.

7. TOXICITY OF TNF BASED IHP

IHP is an extensive operation as described above and usually lasts from 6-8 hours. Morbidity arises from the surgery as well as the agents used. Significant perioperative complications including hemorrhage, respiratory failure, and pleural effusion have been reported (66, 67). The mortality associated with the procedure has improved with experience and currently ranges from 0 to 6% (33, 65, 68-71). More recent studies have utilized TNF and melphalan or melphalan alone. The most common grade 3-4 toxicities associated with TNF in IHP are a transient rise in liver function tests and systemic hypotension. Liver enzymes characteristically return to preoperative levels approximately in 1-4 weeks after surgery and this transient elevation does not appear to have a significant effect on morbidity or mortality (33, 69, 70, 72). Elevated transaminases can also be seen with other agents. Weight gain, thrombocytopenia, tachycardia and fever have also been reported in the literature when TNF is used in hepatic perfusion without long term sequelae (33, 70).

Systemic toxicity associated with TNF can be observed after IHP when perfusate leak is controlled to the point where it is not measurable. One of the first studies focusing on the toxicities associated with TNF in IHP, independent of systemic exposure, came from the US National Cancer Institute in 2001. Lans *et al* compared hemodynamic parameters and cytokine release in patients with isolated liver metastases from colon cancer treated with IHP using melphalan alone (n=17) or melphalan and TNF (n=15). Complete vascular isolation was confirmed using the I-131 radio labeled albumin monitoring technique. Patients who received TNF exhibited significantly higher mean heart rate, lower systolic blood pressure, and higher peak mean pulmonary artery pressure compared to those patients treated with melphalan alone (Figure 5). The differences in hemodynamic parameters were gone after 48-60 hours. Hypotension was adequately treated with fluid resuscitation. Significantly elevated levels of IL-6 and IL-8 were observed in the TNF-treated patients and these cytokine levels returned to baseline within 24 hours (Table 3). The peak serum values of IL-6 and IL-8 occurred 4 to 6 hours after the procedure and were coincident with the maximum changes in systolic blood pressure observed in the patients receiving TNF. A transient elevation in serum bilirubin was observed in patients treated with TNF but not in those patients

Table 3. Systemic cytokine concentrations measured immediately after IHP with or without TNF. Time 0 is defined as the point when native blood flow to the liver had been re-established

Interleukin	Perfusate	0 hours after IHP	4-6 hours after IHP	24 hours after IHP
Mean serum IL-6 (pg/ml)	+ TNF	312 ± 43	23,543 ± 4,144	478 ± 95
Mean serum IL-6 (pg/ml)	- TNF	287 ± 31	841 ± 335	265 ± 77
Mean serum IL-8 (pg/ml)	+ TNF	250 ± 73	7,333 ± 1,113	53 ± 14
Mean serum IL-8 (pg/ml)	- TNF	65 ± 13	274 ± 42	52 ± 7

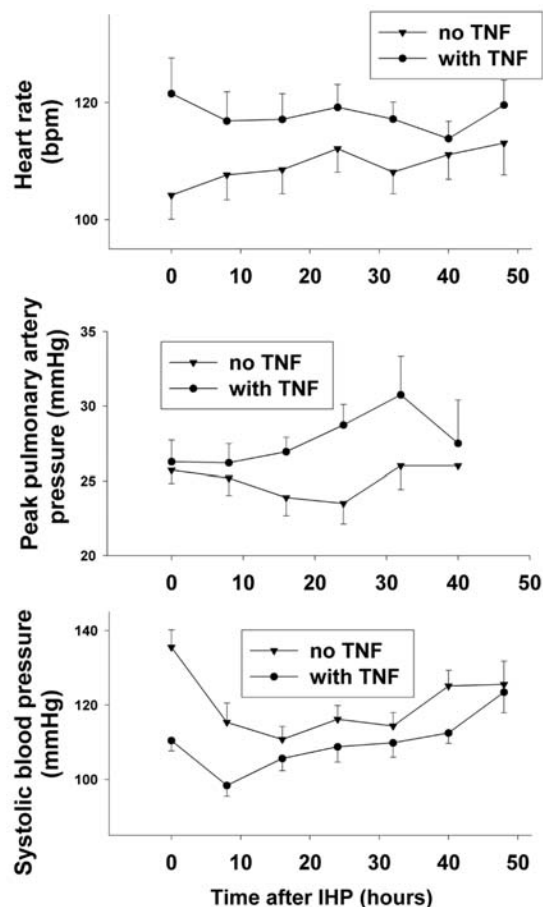

Figure 5. Mean heart rate, peak pulmonary artery pressure, and systolic blood pressure in patients after IHP with or without TNF. In patients receiving TNF, heart rate and peak mean pulmonary artery pressure were significantly higher and systolic blood pressure was significantly lower in patients receiving TNF compared with patients not treated with TNF.

receiving melphalan alone (Figure 6). In addition, patients treated with TNF exhibited significantly lower post-operative platelet counts. None of the patients required treatment for thrombocytopenia (73).

Whether the hemodynamic changes observed after TNF-based IHP are a direct result of elevated cytokines is unknown. Increased serum levels of IL-6 and

IL-8 have been linked to the hypotension in septic patients (74-76). Elevated serum levels of IL-6 in septic patients have also been associated with toxicities similar to those seen in IHP patients treated with TNF such as thrombocytopenia and changes in heart rate (77, 78). The liver is a metabolically active organ that releases cytokines in response to TNF which may account for the systemic toxicity observed in patients treated with TNF despite complete vascular isolation (79). However, the hemodynamic changes, cytokine release, and alterations in post-operative laboratory values in patients treated with TNF-based IHP are transient and do not appear to be of major clinical significance.

8. RESULTS OF TNF BASED IHP

IHP has been used with a variety of cytostatic agents on metastatic tumors of different origins. The treatment is often used in patients with tumors refractory to systemic therapy or in patients ineligible for other methods of localized therapy. Although response criteria have not been standardized, the majority of studies discussed here define partial response as > 50% reduction in tumor by imaging studies. The duration of response in IHP is variable. The outcomes of the most common histologies treated with TNF-based IHP are discussed below.

8.1. Colorectal cancer

Most of the experience with TNF-based IHP comes from treatment of unresectable CRC metastases. These trials with their results are summarized in Table 4. The largest studies of IHP come from the U.S. National Cancer Institute. The first large Phase II trial of TNF-based IHP was from Alexander *et al* in which 34 patients, 26 of whom had metastatic CRC, were treated with TNF and melphalan. This study demonstrated an overall response rate of 75% for a mean duration of 15 months (69). Bartlett and colleagues reported a follow-up study from that institution of IHP in 50 patients with CRC metastases in 2001. Thirty-two patients received IHP alone with 1 mg of TNF and 1.5 mg/kg of melphalan and 19 patients underwent hyperthermic IHP with melphalan alone followed by HAI with floxuridine and leucovorin. Twenty-six patients had received prior therapy that had failed to control their disease. There was an overall response rate of 76%, all partial, with a median duration of 10.5 months. Of the patients treated with IHP alone, 77% demonstrated partial response with a 16 month median survival. The patients treated with IHP followed by HAI had a 74% response rate and 27 month median survival (33). Currently TNF is no longer available in the United States for clinical trials in IHP and recent studies with melphalan alone demonstrate response rates of 40-60% and comparable median survival of 12-17 months (71, 80).

The investigators from the NCI have presented an updated but unpublished analysis of IHP in 120 patients with unresectable CRC liver metastases who underwent a 60 minute IHP with melphalan (n=69), TNF (n=10), or both (n=41). Wilcoxon rank sum and Fisher's exact tests were used to compare parameters by response category; survival and hepatic progression-free survival probabilities

Table 4. Results of IHP in patients with metastatic colorectal cancer

Reference	N	Treatment	Overall Response	Survival	Comments
67.	50 (26 CRC)	5-FU 29 pts. with additional HAI	50% (22% complete)	Median 14 mos. (18 mos. w/HAI)	8% post operative mortality
79.	6	Melphalan TNF	83% median 4.5. mos	Median 10 mos.	33% mortality infusion via HA and PV
69.	34 (26 CRC)	TNF Melphalan	75% mean 15 mos.	Not reported	3% post operative mortality
81.	12 (6 CRC)	Melphalan + TNF (6)	60%	Mean 1 month	
35.	11 (5 CRC)	Melphalan TNF	27% mean 6 mos	Median 16 mos.	No response for 3 CRC cases
33.	51	Melphalan +TNF (32) Melphalan + HAI (19)	76% all parital median 10.5. mos.	Median 16 mos (IHP alone) 27 mos. (+ RFA)	Response duration longer in HAI group (14.5. vs 8.5. mos.)
70.	7	Melphalan +TNF (5) TNF alone (2)	71% all partial median 10 mos.	Mean 19.7. mos.	2 patients with TNF only – no response
68.	73	Melphalan	59% median 7.7. mos.	Mean 28.8. mos.	6% mortality
80.	25	Melphalan	60% median 12 mos.	Median 12 mos. 28% 2-year survival	Preceeded by Irinotecan-based therapy
71.	30	Melphalan	43% median 11.5. mos.	Median 16.9. mos.	

were calculated by the Kaplan-Meier method, with log-rank (Mantel-Haenszel) tests used to determine the significance of the difference between pairs of Kaplan-Meier curves; parameters jointly associated with survival or hepatic progression-free survival were determined using Cox proportional hazards models. There were 69 responses in 114 evaluable patients for an overall radiographic response rate of 61 percent. Interestingly, there was no clinically meaningful anti-tumor activity in a small cohort of patients treated with TNF alone; there were 4 of 10 who experienced a partial response all of which were limited in duration. Age, pre-op CEA, prior chemotherapy, tumor burden, and post-IHP HAI therapy were not associated with response; however, total melphalan dose and combination melphalan and TNF were each associated with response. In other words, those patients who had TNF were more likely to have a partial or complete response compared to those treated with melphalan alone although this association was only marginally significant. Based on its presumed mechanism of action on tumor associated neovasculature and the fact that CRC liver metastases are hypovascular in nature may explain the relatively limited contribution of TNF in this clinical setting (Figure 7).

8.2. Ocular melanoma

Several studies have reported the use of combination TNF and melphalan IHP in OM in series of metastatic cancers of various histologies (69, 72, 81). However, these studies only consisted of 2-4 patients with liver metastases from OM. One of the earlier studies focusing on IHP in metastatic OM in 22 patients used melphalan alone in 11 patients and melphalan with TNF in 11 patients. The overall response rate reported was 62% with 2 patients (9.5%) exhibiting a complete response (Table 5). Although the median duration of response was 9 months, it is notable that the duration of response was significantly longer in the patients treated with TNF compared to melphalan alone (14 versus 6 months, respectively). The median overall survival was 11 months (82). The most durable responses were seen in patients treated with TNF and melphalan; one lasting for over 6 years (Figure 8).

8.3. Neuroendocrine tumors

Studies on isolated hepatic perfusion for neuroendocrine metastases are limited. Grover *et al* reported experience using melphalan, melphalan with TNF, and TNF alone in 13 patients. Most patients had > 25% of the liver involved with a median number of 40 tumors. A partial response was observed in 50% of patients with a marginal response in an additional 3 patients. Only 2 patients had functioning tumors, and therefore quality of life was not formally assessed. However, 1 patient reportedly had relief of symptoms for at least 3 years. The median actuarial survival was 48 months. There were no intraoperative deaths and there was one perioperative mortality from multi-system organ failure. The most common complication was a transient rise in liver function tests consistent with other experiences with IHP (83). In extensively metastatic NET to the liver, IHP is a viable option; however, response rates are generally very good in this patient population and it is not known if TNF contributes to the anti-tumor activity.

8.4. Primary hepatic tumors

There are few reports of IHP in primary liver cancer. Many patients with HCC present with evidence of cirrhosis or hypertension and therefore are not candidates for IHP. Feldman *et al.* reported the results of IHP in 9 patients with primary liver cancer (5 with HCC and 4 with cholangiocarcinoma). All treatments were performed under conditions of hyperthermia and 3 of the 9 patients received TNF with melphalan while 6 patients were treated with melphalan alone. There was a partial radiographic response in 67% of patients for a mean duration of 7.7. months. The mean survival reported was 15 months with a 27% 1-year survival. There were no perioperative deaths and the most common complications were fever, weight gain, and a transient rise in liver function tests (84). There have been other small studies of IHP for primary liver tumors without TNF. Lise *et al* reported 10 patients receiving hyperthermic IHP using melphalan with 2 perioperative deaths and a 63% overall response rate (85). Haefstrom *et al* demonstrated a partial response in 1 out of 4 patients treated with melphalan-based IHP without TNF (86).

Table 5. Response data after IHP with or without TNF for patients with ocular melanoma.

Variable	Total	Melphalan	Melphalan with TNF
N	22	11	11
Not assessable (n)	1	1	0
Total assessable (n)	21	10	11
CR, n (%)	2 (9.5%)	2 (0%)	2 (18%)
PR, n (%)	11 (52%)	7 (70%)	4 (36%)
Overall (CR + PR), n (%)	13 (62%)	7 (70%)	6 (54.5%)
Median duration of in-field response (mo)	9 (5-50)	6 (2-13)	14 (6-50)

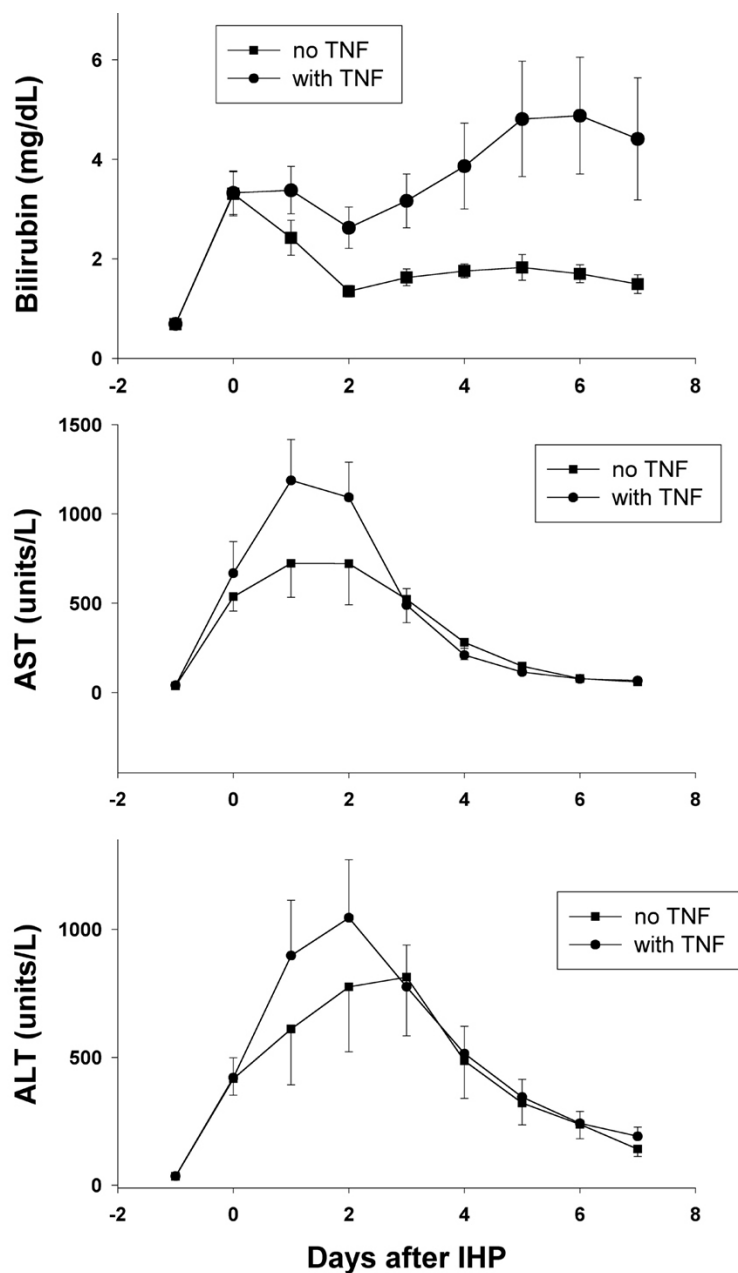

Figure 6. Hepatic bilirubin and transaminase levels in patients undergoing IHP with melphalan alone (n=17) and with melphalan and TNF (n=15).

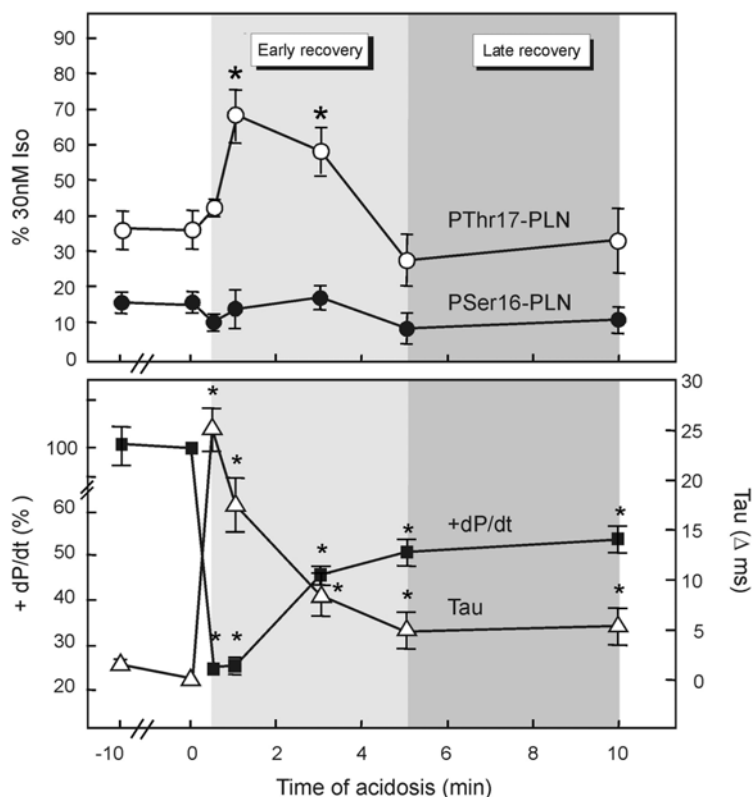

Figure 7. Gadolinium-enhanced $T1$ -weighted magnetic resonance imaging (MRI) scans through the liver of a patient with colon cancer metastases to the liver. Images are from a patient taken before and 10 months after IHP with melphalan and TNF. The patient had previously been treated with systemic 5-FU and leucovorin followed by intra-arterial floxuridine and leucovorin.

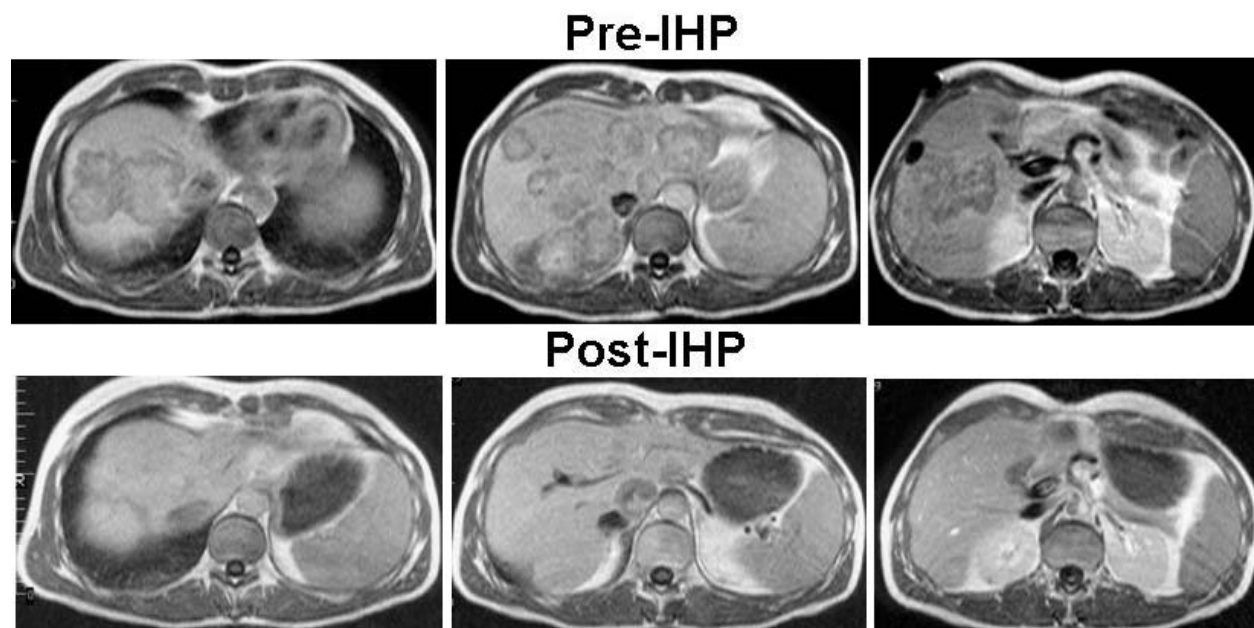

Figure 8. Gadolinium-enhanced $T1$ -weighted MRI of the liver before and 5 years after IHP with melphalan and TNF in a 38-year-old male with metastatic ocular melanoma. The patient was free of disease after resection of two perihepatic masses, presumed to be lymph nodes, 2 years after IHP and resection of a solitary brain metastasis 28 months after IHP.

9. CONCLUSIONS

The role of TNF in IHP has not been definitively established. Despite evidence that the addition of TNF may improve response rates in patients with CRC liver metastases and prolong response duration in ocular melanoma, it is unclear whether this translates to other histologies. There are several empirical advantages of using TNF in isolated perfusion as outlined in this chapter. However, given the additional toxicities associated with TNF in IHP, further studies are warranted to determine whether TNF confers a clinical advantage.

9. REFERENCES

1. William Jamagin, Methat Gonen, Yuman Fong, Ronald DeMatteo, Leah Ben Porat, Sarah Little, Carlos Corvera, Sharon Weber, and Leslie Blumgart: Improvement in perioperative outcome after hepatic resection: analysis of 1,803 consecutive cases over the past decade. *Annals of Surgery* 236, 397-406 (2002)
2. Elizabeth Feldman, Peter Wu, Michael Gnant, David Bartlett, Steven Libutti, James Pingpank, and Richard Alexander: Treatment of patients with unresectable primary hepatic malignancies using hyperthermic isolated hepatic perfusion. *J GI Surg* 8, 200-207 (2004)
3. Josep Llovet, Andrew Burroughs, and Jordi Bruix: Hepatocellular carcinoma. *Lancet* 362, 1907-1917 (2003)
4. Andrew Zhu, Lawrence. Blaszkowsky, David Ryan, Jeffrey Clark, Alona Muzikansky, Kerry Horgan, Susan Sheehan, Kelly Hale, Peter Enzinger, Pankaj Bhargava, and Keith Stuart: Phase II study of gemcitabine and oxaliplatin in combination with bevacizumab in patients with advanced hepatocellular carcinoma. *Journal of Clinical Oncology* 24, 1898-1903 (2006)
5. Geoffrey Falkson, Charles Moertel, Phillip Lavin, Florence Pretorius, and Paul. Carbone: Chemotherapy studies in primary liver cancer: a prospective randomized clinical trial. *Cancer* 42, 2149-2156 (1978)
6. R. T. Chlebowski, A. Brzechwa-Adjukiewicz, A. Cowden, J. B. Block, M. Tong, and K.K. Chan: Doxorubicin (75 mg/m²) for hepatocellular carcinoma: clinical and pharmacokinetic results. *Cancer Treat. Rep.* 68, 487-491 (1984)
7. Z. Guan, Y. Wang, S. Maoleekoonpaiboj, Z. Chen, W.S. Kim, V. Ratanatharathorn, W. H. Reece, T. W. Kim, and M. Lehnert: Prospective randomised phase II study of gemcitabine at standard or fixed dose rate schedule in unresectable hepatocellular carcinoma. *British Journal of Cancer* 89, 1865-1869 (2003)
8. D. Singhal, T.M. van Gulik, and D. J. Gouma: Palliative management of hilar cholangiocarcinoma. *Surg. Oncol.* 14, 59-74(2005)
9. Christopher Anderson, C. Wright Pinson, Jordan Berlin, and Ravi Chari: Diagnosis and treatment of cholangiocarcinoma. *Oncologist* 9, 43-57 (2004)
10. Ahmedin Jemal, Rebecca Siegel, Elizabeth Ward, Taylor Murray, Jiaquan Xu, Carol Smigal, and Michael Thun: Cancer

Statistics 2006. *CA Cancer Journal for Clinicians* 56, 106-130 (2006)

11. Timothy Pawlik and Michael Choti: Surgical therapy for colorectal metastases to the liver. *J. Gastrointest. Surg.* 11 1057-1077 (2007)
12. C. H. Kohne, C.E. van, J. Wils, C. Bokemeyer, M. El-Serafi, M. P. Lutz, M. Lorenz, P. Reichardt, H. Ruckle-Lanz, N. Frickhofen, R. Fuchs, H. G. Mergenthaler, T. Langenbuch, U. Vanhoefer, P. Rougier, R. Voigtman, L. Muller, B. Genicot, O. Anak, and B. Nordlinger: Phase III study of weekly high-dose infusional fluorouracil plus folinic acid with or without irinotecan in patients with metastatic colorectal cancer: European Organisation for Research and Treatment of Cancer Gastrointestinal Group Study 40986. *Journal of Clinical Oncology* 23 4856-4865 (2005)
13. J. Y. Douillard, D. Cunningham, A. D. Roth, M. Navarro, R. D. James, P. Karasek, P. Jandik, T. Iveson, J. Carmichael, M. Alakl, G. Gruia, L. Awad, and P. Rougier: Irinotecan combined with fluorouracil compared with fluorouracil alone as first-line treatment for metastatic colorectal cancer: a multicentre randomised trial. *Lancet* 355, 1041-1047 (2000)
14. James Lee and Edward Chiu: An update on treatment advances for the first-line therapy of metastatic colorectal cancer. *Cancer J* 13, 276-281 (2007)
15. J. C. Becker, P. Terheyden, E. Kampgen, S. Wagner, C. Neumann, D. Schadendorf, A. Steinmann, G. Wittenberg, W. Lieb, and E. B. Brocker: Treatment of disseminated ocular melanoma with sequential fotemustine, interferon alpha, and interleukin 2. *British Journal of Cancer* 87, 840-845 (2002)
16. Evangelos Gragoudas, Kathleen Egan, Johanna Seddon, Robert Glynn, Sandra Walsh, Susan Finn, John Munzenrider, and M. Spar: Survival of patients with metastases from uveal melanoma. *Ophthalmology* 98, 383-390 (1991)
17. Elizabeth Feldman, James Pingpank, and Richard Alexander: Regional treatment options for patients with ocular melanoma metastatic to the liver. *Ann Surg Oncol.* 11, 290-297 (2004)
18. Seppo Pyrhonen: The treatment of metastatic uveal melanoma. *European Journal of Cancer* 34 Suppl 3:S27-30., S27-S30 (1998)
19. Serge Leyvraz, Vito Spataro, Jean Bauer, Sandra Pampallona, Remy Salmon, Thierry Dorval, Reto Meuli, Michel Gillet, Ferdy Lejeune, and Leonidas Zografos: Treatment of ocular melanoma metastatic to the liver by hepatic arterial chemotherapy. *Journal of Clinical Oncology* 15, 2589-2595 (1997)
20. R. Arnold, M. E. Trautmann, W. Creutzfeldt, R. Benning, M. Benning, C. Neuhaus, R. Jürgensen, K. Stein, H. Schäfer, C. Bruns, and H.-J. Drenner: Somatostatin analogue octreotide and inhibition of tumour growth in metastatic endocrine gastroenteropancreatic tumours. *Gut* 38, 430-438 (1996)
21. Robert Sutcliffe, Donal Maguire, John Ramage, Mohamed Rela, and Nigel Heaton: Management of neuroendocrine liver metastases. *Am J Surg* 187, 39-46 (2004)

22. Boris Kuvshinov and Yuman Fong: Surgical therapy of liver metastases. *Seminars in Oncology* 34, 177-185 (2007)
23. Steven Curley, Francesco Izzo, Eddie Abdalla, and J. Nicholas Vauthey: Surgical treatment of colorectal cancer metastasis. *Cancer Metastasis Rev* 23, 165-182 (2004)
24. Stefaan Mulier, Yicheng Ni, Jacques Jamart, Theo Ruers, Guy Marchal, and Luc Michel: Local recurrence after hepatic radiofrequency coagulation: multivariate meta-analysis and review of contributing factors. *Annals of Surgery* 242, 158-171 (2005)
25. W. Y. Lau, T. W. Leung, S. C. Yu, and S. K. Ho: Percutaneous local ablative therapy for hepatocellular carcinoma: a review and look into the future. *Annals of Surgery* 237, 171-179 (2003)
26. Josep Llovet and Jordi Bruix: Systematic review of randomized trials for unresectable hepatocellular carcinoma: Chemoembolization improves survival. *Hepatology* 37, 429-442 (2003)
27. John Touzios, James Kiely, Susan Pitt, William Rilling, Edward Quebbeman, Stuart Wilson, and Henry Pitt: Neuroendocrine hepatic metastases: does aggressive management improve survival? *Annals of Surgery* 241, 776-783 (2005)
28. N. B. Ackerman, W. M. Lien, and N. A. Silverman: The blood supply of experimental liver metastases. III. The effects of acute ligation of the hepatic artery or portal vein. *Surgery* 71, 636-641 (1972).
29. Dominique Elias, Thierry de Baere, Lucas Sideris, and Michel Ducreux: Regional chemotherapeutic techniques for liver tumors: current knowledge and future directions. *Surgical Clinics of North America* 84, 607-625 (2004)
30. Robert. Ausman and J. Bradley Aust: Isolated perfusion of the liver with HN2. *Surgical Forum* 10, 77-79 (1960)
31. Anthony Asher, James Mulé, Cheryl Reichert, Eitan Shiloni, and Steven Rosenberg: Studies on the anti-tumor efficacy of systemically administered recombinant tumor necrosis factor against several murine tumors in vivo. *Journal of Immunology* 138, 963-974 (1987)
32. Amelia Grover and Richard Alexander: The past decade of experience with isolated hepatic perfusion. *Oncologist* 9, 653-664 (2004)
33. David Bartlett, Steven Libutti, William Figg, Douglas Fraker, and Richard Alexander: Isolated hepatic perfusion for unresectable hepatic metastases from colorectal cancer. *Surgery* 129, 176-187 (2001)
34. Richard Alexander, David Bartlett, and Steven Libutti: Current status of isolated hepatic perfusion with or without tumor necrosis factor for the treatment of unresectable cancers confined to liver. *The Oncologist* 5, 416-424 (2000)
35. P. Lindner, M. Fjalling, L. Hafstrom, H. Nielsen, and H. Mattson: Isolated hepatic perfusion with extracorporeal oxygenation using hyperthermia tumour necrosis factor alpha and melphalan. *Eur J Surg Oncol*, 25, 179-185 (1999)
36. Richard Alexander and Andrew Feldman: Tumor necrosis factor: Basic principles and clinical application in systemic and regional cancer treatment, In: *Biologic Therapy of Cancer*. Ed: Rosenberg S, Lippincott Williams and Wilkins, PA (2000).
37. K. Kitamura, H. Kuwano, H. Matsuda, Y. Toh, H. Masuda, and K. Sugimachi: Synergistic effects of intratumor administration of cis-diamminedichloroplatinum(II) combined with local hyperthermia in melanoma bearing mice. *J Surg Oncol* 51, 188-194 (1992)
38. R. C. Miller, M. Richards, C. Baird, S. Martin, and E. J. Hall: Interaction of hyperthermia and chemotherapy agents; cell lethality and oncogenic potential. *International Journal of Hyperthermia* 10, 89-99 (1994)
39. Lloyd Old: Tumor necrosis factor (TNF). *Science* 230, 630-632 (1985)
40. M. J. Shear, F. C. Turner, A. Perrault, and J. Shorelton: Chemical treatment of tumors. V. Isolation of the hemorrhage-producing fraction from *Serratia marcescens* (Bacillus prodigiosus) culture filtrate. *Journal of the National Cancer Institute* 81-97 (1943)
41. Murray Shear: Chemical treatment of tumors, IX. Reactions of mice with primary subcutaneous tumors to injection of a hemorrhage-producing bacterial polysaccharide. *Journal of the National Cancer Institute* 4, 461-476 (1944)
42. William. O'Malley, Betty Achinstein, and Murray Shear: Action of bacterial polysaccharide on tumors. II. Damage of sarcoma 37 by serum of mice treated with *Serratia marcescens* polysaccharide, and induced tolerance. *Nutr Rev* 46, 389-391 (1988)
43. E. M. Hersh, B. S. Metch, F. M. Muggia, T. D. Brown, R. P. Whitehead, G. T. Budd, J.J. Rinehart, E.D. Crawford, J.D. Bonnet, and B.C. Behrens: Phase II studies of recombinant human tumor necrosis factor alpha in patients with malignant disease: A summary of the Southwest Oncology Group experience. *Journal of Immunotherapy* 10, 426-431 (1991)
44. H. Gamm, A. Lindemann, R. Mertelsmann, and F. Herrmann: Phase I trial of recombinant human tumour necrosis factor α in patients with advanced malignancy. *European Journal of Cancer* 27, 856-863 (1991)
45. Kiyo Kimura, Tetsuo Taguchi, Ichiro Urushizaki, Ryuzo Ohno, Ohno Abe, Hisashi Furue, Takao Hattori, Hidehito Ichihashi, Kiyoshi Inoguchi, Hisashi Majima, Hisanobu Niitani, Kazuo Ota, Tatsuo Saito, Shoji Suga, Yozo Suzuki, Akira Wakui, and Kazumasa Yamada: Phase I study of recombinant human tumor necrosis factor. *Cancer Chemotherapy and Pharmacology* 20, 223-229 (1987)
46. Joan Schiller, Barry. Storer, Patricia. Witt, Dona Alberti, Mary Beth Tombes, Rhoda Arzoomanian, Richard Proctor, Donna McCarthy, Raymond Brown, Stephen Voss, Scott Remick, Jean

TNF-based isolated hepatic perfusion

Grem, Ernest Borden, and Donald Trump: Biological and clinical effects of intravenous tumor necrosis factor- α administered three times weekly. *Cancer Res* 51, 1651-1658 (1991)

47. Edward Creagan, John Kovach, Charles Moertel, Stephen Frytak, and Larry Kvoles: A phase I clinical trial of recombinant human tumor necrosis factor. *Cancer*, 62, 2467-2471 (1988)

48. Danielle Lienard, Patricia Ewalenko, Jean-Jacques Delmotti, Nathalie Renard, and Ferdy Lejeune: High-dose recombinant tumor necrosis factor alpha in combination with interferon gamma and melphalan in isolation perfusion of the limbs for melanoma and sarcoma. *J Clin Oncol* 10, 52-60 (1992)

49. Alexander Eggermont, F. Brunstein, D. Grunhagen, and Timo ten Hagen: Regional treatment of metastasis: role of regional perfusion. State of the art isolated limb perfusion for limb salvage. *Ann.Oncol* 15 Suppl 4, iv107-112 (2004)

50. Douglas Fraker, Richard Alexander, David Bartlett, and Steven Rosenberg: A prospective randomized trial of therapeutic isolated limb perfusion (ILP) comparing melphalan (M) versus melphalan, tumor necrosis factor (TNF) and interferon-gamma (IFN): An initial report. *Society of Surgical Oncology* 49, 6 (1996)

51. Mitchell Posner, Danielle Lienard, Ferdy Lejeune, D. Rosenfelder, and J. Kirkwood: Hyperthermic isolated limb perfusion (HILP) with tumor necrosis factor (TNF) alone for metastatic intransit melanoma. *ASCO* 13, 396 (1994)

52. Richard Alexander: Isolation Perfusion. In: *Cancer: Principles & Practice of Oncology*. Eds: Devita V, Hellman S, Rosenberg S, Lippincott Williams and Wilkins, PA (2005).

53. Remso van Horssen, Timo ten Hagen, and Alexander Eggermont: TNF-alpha in cancer treatment: molecular insights, antitumor effects, and clinical utility. *Oncologist* 11, 397-408 (2006)

54. Ikuo Takahashi, Yasunori Emi, Shota Hasuda, Yoshihiro Kakeji, Yoshihiko Maehara and Keizo Sugimachi: Clinical application of hyperthermia combined with anticancer drugs for the treatment of solid tumors. *Surgery* 131, S78-S84 (2002)

55. Jerold Brett, Herwig Gerlach, Peter Nawroth, S Steinberg, G. Godman, and D. Stern: Tumor necrosis factor/cachectin increases permeability of endothelial cell monolayers by a mechanism involving regulatory G proteins. *J Exp Med* 169, 1977-1991 (1989)

56. Herwig Gerlach, Howard Lieberman, Ronald Bach, Gabriel Godman, Jerold Brett, and David Stern: Enhanced responsiveness of endothelium in the growing/motile state to tumor necrosis factor/cachectin. *J Exp Med*, 170, 913-931 (1989)

57. K.S. Mark and D.W. Miller: Increased permeability of primary cultured brain microvessel endothelial cell monolayers following TNF-alpha exposure. *Life Sciences* 64, 1941-1953 (1999)

58. Richard Alexander, Charles Brown, David Bartlett, Steven Libutti, William Figg, Sangeeta Raje, and Ewa Turner: Augmented capillary leak during isolated hepatic perfusion (IHP) occurs via tumor necrosis factor independent mechanisms. *Clin Cancer Res* 4, 2362 (1998)

59. Boudewijn van Etten, Mark de Vries, Marc van Ijken, Titia Lans, Gunter Guetens, G Ambagtsheer, Sandra van Tiel, Gert de Boeck, Ernst de Bruijn, Alexander Eggermont, and Timo ten Hagen: Degree of tumour vascularity correlates with drug accumulation and tumour response upon TNF-alpha-based isolated hepatic perfusion. *British Journal of Cancer* 88, 314-319 (2003)

60. Peter Nawroth, Dan Handley, Gary Matsueda, Robert de Waal, Herwig Gerlach, Dietmar Blohm, and David Stern: Tumor necrosis factor/cachectin-induced intravascular fibrin formation in meth A fibrosarcomas. *J Exp Med* 168, 637-647 (1988)

61. Peter Nawroth and David Stern: Modulation of endothelial cell hemostatic properties by tumor necrosis factor. *Journal of Experimental Medicine* 163, 740-745 (1986)

62. Angelika Bierhaus, Youming Zhang, Youhua Deng, Nigel Mackman, Peter Quehenberger, Michael Haase, Thomas Luther, Marin Muller, Hubert Bohrer, and Johannes Greten: Mechanism of the tumor necrosis factor alpha-mediated induction of endothelial tissue factor. *J Biol Chem* 270, 26419-26432 (1995)

63. Josef Friedl, Markus Puhlmann, David Bartlett, Steven Libutti, Ewa Turner, Michael Gnant, and Richard Alexander: Induction of permeability across endothelial cell monolayers by tumor necrosis factor (TNF) occurs via a tissue factor-dependent mechanism: relationship between the procoagulant and permeability effects of TNF *Blood* 100, 1334-1339 (2002)

64. Douglas Fraker and Michael Soulen: Regional therapy of hepatic metastases *Hematol Oncol Clin North Am* 16, 947-967 (2002)

65. Steven Libutti, David Bartlett, Douglas Fraker, and Richard Alexander: Technique and results of hyperthermic isolated hepatic perfusion with tumor necrosis factor and melphalan for the treatment of unresectable hepatic malignancies. *Journal of the American College of Surgeons* 191, 519-530 (2000)

66. Paul Lindnér, Martha Fjälling, Larsolof Hafström, H Kierulff-Nielsen, Jonas Mattsson, Tore Schersten, Magnus Rizell, and Peter Naredi: Isolated hepatic perfusion with extracorporeal oxygenation using hyperthermia, tumour necrosis factor alpha and melphalan. *Eur J Surg Oncol* 25, 179-185 (1999)

67. Karl Schwemmler, Kristian Link, and Bernd Rieck: Rationale and indications for perfusion in liver tumors: Current data. *World Journal of Surgery* 11, 534-540 (1987)

68. Joost Rothbarth, Milan Pijl, Alexander Vahrmeijer, Henk Hartgrink, Fred Tijl, Peter Kuppen, Rob Tollenaar, and Cornelis van de Velde: Isolated hepatic perfusion with high-dose melphalan for the treatment of colorectal metastasis confined to the liver. *British Journal of Surgery* 90, 1391-1397 (2003)

69. Richard Alexander, David Bartlett, Steven Libutti, Douglas Fraker, Tammy Moser, and Steven Rosenberg: Isolated hepatic perfusion with tumor necrosis factor and melphalan for unresectable cancers confined to the liver. *J Clin Oncol* 16, 1479-1489 (1998)

70. Richard Alexander, Steven Libutti, David Bartlett, James Pingpank, Karen Kranda, Cynthia Helsabeck, and Tatiana Beresnev: Hepatic vascular isolation and perfusion for patients with progressive unresectable liver metastases from colorectal carcinoma refractory to previous systemic and regional chemotherapy. *Cancer* 95, 730-736 (2002)
71. Leo van Iersel, Mariette Verlaan, Alexander Vahmeijer, Els van Persijn van Meerten, Fred Tijl, Richard Sparidans, Harald Gelderblom, Peter Kuppen, Rob.Tollenaar, and Cornelis van de Velde: Hepatic artery infusion of high-dose melphalan at reduced flow during isolated hepatic perfusion for the treatment of colorectal metastases confined to the liver: A clinical and pharmacologic evaluation. *European Journal of Surgical Oncology* 33, 874-881 (2007)
72. Dimitrios Kehagias, Lia Mouloupoulos, Vassilios Smiriotis, Agathi Pafiti, Stamos Ispanopoulos, and Lampos Vlahos: Imaging findings in primary carcinoid tumour of the liver with gastrin production. *British Journal of Radiology* 72, 207-209 (1999)
73. Titia Lans, David Bartlett, Steven Libutti, Michael Gnant, David Liewehr, David Venzon, Ewa Turner, and Richard Alexander: Role of tumor necrosis factor (TNF) on toxicity and cytokine production following isolated hepatic perfusion (IHP). *Clinical Cancer Research* 7, 784-790 (2001)
74. Erick Hack, Ronald De Groot, Richelle Felt-Bersma, Jan Nuijens, Robertus Straak van Schijndel, Anke Eerenberg-Belmer, Lambertus Thijs, and Lucien Aarden: Increased plasma levels of interleukin-6 in sepsis. *Blood* 74, 1704-1710 (1989)
75. Erick Hack, Magreet Hart, Robertus Straak van Schijndel, Anke Eerenberg, Jan Nuijens, Lambertus Thijs, and Lucien Aarden: Interleukin-8 sepsis: Relation to shock and inflammatory mediators. *Infect Immun* 60, 2835-2842 (1992)
76. Cornelia Marty, Benoit Misset, Fabienne Tamion, Catherine Fitting, Jean Carlet, and Jean-Marc Cavaillon: Circulating interleukin-8 concentrations in patients with multiple organ failure of septic and nonseptic origin. *Critical Care Medicine*, 22, 673-679 (1994)
77. Pierre Damas, Didier Ledoux, Monique Nys, Yvonne Vrindts, Donat de Groot, Paul Franchimont, and Maurice Lamy: Cytokine serum level during severe sepsis in human IL-6 as a marker of severity. *Annals of Surgery* 215, 356-362 (1992)
78. Harry Moscovitz, Frances Shofer, Harold Mignott, Amy Behrman, and Laura Kilpatrick: Plasma cytokine determinations in emergency department patients as a predictor of bacteremia and infectious disease severity. *Critical Care Medicine* 22, 1102-1107 (1994)
79. Mark de Vries, Inne Borel, Anton Swaak, Erick Hack, Cornelis van de Velde, Theo Wiggers, Rob Tollenaar, Peter Kuppen, and Alexander Eggermont: Acute-phase response patterns in isolated hepatic perfusion with tumour necrosis factor alpha (TNF-alpha) and melphalan in patients with colorectal liver metastases. *Eur. J. Clin. Invest* 29, 553-560 (1999)
80. Richard Alexander, Steven Libutti, James Pingpank, David Bartlett, Cynthia Helsabeck, and Tatiana Beresneva: Isolated hepatic perfusion for the treatment of patients with colorectal cancer liver metastases after irinotecan-based therapy. *Ann Surg Oncol* 12, 138-144 (2005)
81. Karl Oldhafer, Markus Freker, Hauke Lang, Joachim Fauler, Peer Flemming, Ekkehard Schmoll, Silvio Nadalin, Laura Moreno, and Rudolf Pichlmayr: High-dose mitomycin C in isolated hyperthermic liver perfusion for unresectable liver metastases. *J Invest Surg* 11, 393-400 (1998)
82. Richard Alexander, Steven Libutti, David Bartlett, Markus Puhlmann, Douglas Fraker, and Lisa Bacheneimer: A phase I-II study of isolated hepatic perfusion using melphalan with or without tumor necrosis factor for patients with ocular melanoma metastatic to liver. *Clin Cancer Res* 6, 3062-3070 (2000)
83. Amelia Grover, Steven Libutti, James Pingpank, Cynthia Helsabeck, Tatiana Beresnev, and Richard Alexander, Jr.: Isolated hepatic perfusion for the treatment of patients with advanced liver metastases from pancreatic and gastrointestinal neuroendocrine neoplasms. *Surgery* 136, 1176-1182 (2004)
84. Elizabeth Feldman, Peter Wu, Tatiana Beresneva, Cynthia Helsabeck, Montessa Rodriguez, David Bartlett, Steven Libutti, James Pingpank, and Richard Alexander: Treatment of patients with unresectable primary hepatic malignancies using hyperthermic isolated hepatic perfusion. *J Gastrointest Surg* 8, 200-207 (2004)
85. Mario Lise, Pierluigi Pilati, Pierpaolo Da Pian, Simone Mocellin, Carlo Ori, Dario Casara, Carlo Rossi, Tanya Darisi, Susanna Corazzina, and Donato Nitti: Hyperthermic isolated liver perfusion for unresectable liver cancers: pilot study. *J Chemother* 16 Suppl 5, 37-39 (2004)
86. Larsolof Hafström, Stig Holmberg, Peter Naredi, Paul Lindnér, Ann Bengtsson, Goran Tidebrant, and T Scherstén: Isolated hyperthermic liver perfusion with chemotherapy for liver malignancy. *Surgical Oncology* 3, 103-108 (1994)

Abbreviations: HCC: hepatocellular carcinoma, CRC: colorectal carcinoma, OM: ocular melanoma, NET: neuroendocrine tumor, IHP: isolated hepatic perfusion, TNF: tumor necrosis factor alpha, RFA: radiofrequency ablation, TACE: transarterial embolization, HAI: hepatic arterial infusion, LPS: lipopolysaccharide, ECOG: Eastern Cooperative Oncology Group, IVC: inferior vena cava, GDA: gastroduodenal artery, CPM: counts per minute, CEA: carcinoembryonic antigen

Key Words: Liver metastases, Isolation Perfusion, Regional Chemotherapy, Hyperthermia, Colorectal Carcinoma, Hepatocellular Carcinoma, Ocular Melanoma, Neuroendocrine Tumor, Review

Send correspondence to: H. Richard Alexander, Jr., University of Maryland Medical Center, 22 South Greene Street S4B05A, Baltimore, MD 21201, Tel: 410-328-3828, Fax: 410-328-5919, E-mail: hralexander@smail.umaryland.edu

<http://www.bioscience.org/current/vol14.htm>