

## An update on the pathology of neuroendocrine tumors

Elia Guadagno<sup>1</sup>, Marialaura Del Basso De Caro<sup>1</sup>, Luigi Insabato<sup>1</sup>

<sup>1</sup>*Dept of Advanced Biomedical Sciences, Federico II University of Naples, Via Pansini 5, 80131 Naples, Italy*

### TABLE OF CONTENTS

1. Abstract
2. Introduction
3. Matter of terminology
4. Neuroendocrine tumors are now recognized in almost all sites in the body
5. Diagnostic criteria and immunohistochemical markers
6. Grading system
7. Pre-neoplastic lesions
8. Molecular features of NET
9. References

### 1. ABSTRACT

In this review, we highlight different aspects of a specialized tumor subset, neuroendocrine tumors. We discuss the terminology applied to these tumors, define their precancerous state, diagnostic criteria, immunohistochemical and molecular markers and finally the grading system that is currently applied to these subset of tumors.

### 2. INTRODUCTION

The concept of neuroendocrine cell has evolved over time together with the definition of neuroendocrine tumors (NET). These arise from diffuse neuroendocrine system (DNS), including the pituitary gland, C-cells of the thyroid, parathyroid glands, the endocrine pancreas, gastrointestinal neuroendocrine cells, adrenal medullary tissue, and other scattered neuroendocrine cells of the skin and bronchi, with common embryologic, morphologic and functional features (1). In 1907 Oberndorfer described, for the first time, a special intestinal tumor, the carcinoid, made of a particular cell type, identified by Kulchitsky in the same year (2). In 1914 Pierre Masson, studying carcinoid tumors of the appendix, observed that the neoplastic cells just like the neuroendocrine Kulchitsky cells contained abundant secretory granules strongly staining with silver nitrate (3). Later, Friedrich Feyrter and Anthony Pearse established the concept of a diffuse endocrine cells system, based on a common histochemical property summarized in the acronym "APUD", standing for "amine precursor uptake and decarboxylation" (4-6). Neuroendocrine is the interaction between the endocrine and the nervous system. Cells and tumors of the DNS may be divided in two main groups: neural type (neuroblastoma, pheocromocytoma and paraganglioma) and epithelial type (NET from many sites).

### 3. MATTER OF TERMINOLOGY

One of the most controversial and debated system of classification is represented by the group of the neuroendocrine tumors. The WHO classification system for gastrointestinal NET has changed in 2000, 2004 and 2010; to date the last classification (7) is a matter of argument. Certainly, the broad heterogeneity characterizing NET is one of the most important factor determining this changeability in nomenclature.

Already in 2000 the term carcinoid (carcinoma-like) had been abolished from the WHO classification (8-10) of gastrointestinal neuroendocrine tumors, because considered too "optimistic". The term neuroendocrine carcinoma was preferred and confirmed in 2004 (11). Every tumor that had demonstrated a malignant behavior (metastasis or gross local invasion) had to be called "carcinoma", even though it was well differentiated. The 2010 WHO classification of gastroenteropancreatic NET (GEP-NET) adopted the recommendations of the European Neuroendocrine Tumor Society, according to which the term carcinoma should be reserved to poorly differentiated neoplasms. At present, three categories for GEP-NET are recognized: 1. Neuroendocrine tumor, grade 1 (G1); 2. Neuroendocrine tumor, grade 2 (G2); 3. Neuroendocrine carcinoma, grade 3 (G3), including small cell carcinoma and large cell neuroendocrine carcinoma. This categorization is based on the mitotic activity and on mindbomb homolog 1 (MIB1/Ki-67) proliferative index (Table 1).

The term carcinoid persists within neuroendocrine tumors of the lung and thymus (2004 WHO classification) (12); they are currently classified in typical carcinoid, atypical carcinoid, small-cell lung carcinoma (SCLC), and large-cell neuroendocrine

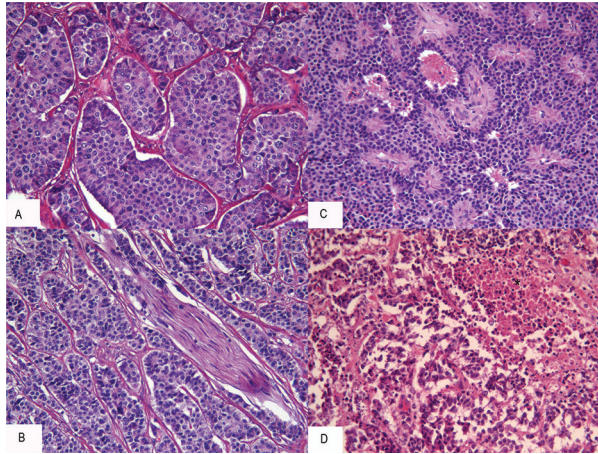

**Figure 1.** Morphologic patterns of well differentiated neuroendocrine tumors (G1): neoplastic cells are arranged in nests (A) or in pseudoglandular structures (C); sometimes perineural invasion can be observed (B). When the neoplasm is poorly differentiated (D), it is patternless and shows foci of necrosis (upper right corner). (H-E stain, 20x).

**Table 1.** Grading system of gastrointestinal NET

Grade	Gep-net (ENETS-WHO 2010)
Low	<2 mitoses/10HPF AND Ki67 index<3%
Intermediate	2-20 mitoses/10HPF OR Ki67 index=3-20%
High	>20 mitoses/10HPF OR Ki67>20%

**Table 2.** Grading system of NET of Lung and Thymus

Grade	Lung-Thymus (WHO 2004)
Low	<2 mitoses/10HPF AND No necrosis (Figure 6)
Intermediate	2-10 mitoses/10HPF OR Foci of necrosis
High	>10 mitoses/10HPF (Figure 7)

carcinoma (LCNEC). Their separation rests primarily on the mitotic rate and the presence or absence of necrosis and, in the case of separating SCLC from LCNEC, on cell morphology (Table 2). Very recently authors (13-15) reported a considerable interobserver variation in the histopathological classification of lung carcinoids, suggesting additional immunomarkers such as Ki-67 or orthopedia homeobox, to improve classification and prediction of prognosis.

#### 4. NEUROENDOCRINE TUMORS ARE NOW RECOGNIZED IN ALMOST ALL SITES IN THE BODY

Most of NET arise from the gastroentero pancreatic (GEP) district, hence the distinction in GEP and non-GEP neuroendocrine tumors: among these, the most common sites are the appendix, ileum and rectum. Besides

the pulmonary site, many different extragastrointestinal sites have been reported to occur (16-21).

Regarding the genital system, NET are more common in females; most are uterine small cell carcinomas or ovarian carcinoids (20-23). Most male genital tract NET are prostatic small cell carcinomas or testicular carcinoids. The prostate contains the largest number of neuroendocrine cells of any genitourinary organ. Most of these cells contain chromogranin A and serotonin (24). In histologically typical prostate adenocarcinoma, particular attention has been given to the presence of eosinophilic neuroendocrine cells which stained positively with chromogranine A. The term Paneth-like cells has been used to describe these neuroendocrine cells (25). Pure neuroendocrine prostate cancers are rare but extraordinarily aggressive, resistant to therapy and associated with poor survival (26-27). Small cell carcinoma of the prostate is a subtype of prostate cancer with unique clinical features and accounts for no more than 1% of all prostatic malignancies. They do not express androgen receptors (AR) or prostate specific antigen (PSA) (28-29). Typically they are discovered at an advanced stage or as recurrences of castration-resistant adenocarcinoma following treatment with hormonal therapy (30-33).

Neuroendocrine tumors frequently metastasize to the liver, but the liver itself rarely is the site of a primary tumor. A review of the English literature in 2005 reported 95 cases of primary hepatic neuroendocrine tumors (34).

Merkel cell carcinoma (MCC) is the currently preferred term for a distinctive cutaneous malignancy belonging to the family of neuroendocrine tumors (35-37). It is an aggressive neoplasm that can cause distant metastasis to the lungs, liver, bones or to the regional lymph nodes (38). Occasionally, a morphologically and genetically typical MCC is found in a lymph node (most often inguinal), in the absence of a primary skin tumor (39,40). The diagnosis of Merkel cell carcinoma can even be reliably made on cytological specimens obtained by fine needle aspiration biopsy (41). This tumor seems to be associated with ultraviolet light exposure and with a recently discovered polyomavirus (42-44). In 2010, a consensus staging system for MCC was adopted worldwide (45).

#### 5. DIAGNOSTIC CRITERIA AND IMMUNOHISTOCHEMICAL MARKERS

The hallmark of well differentiated neuroendocrine tumors is the presence of small cells with a granular eosinophilic cytoplasm and a well-rounded nucleus, arranged in a neuroendocrine pattern (well-defined nests of tumor cells separated by thin fibrovascular septa or strands of tumor cells arranged in trabeculae, ribbons, festoons) or even in pseudoglandular structures (Figure 1). An intermediate



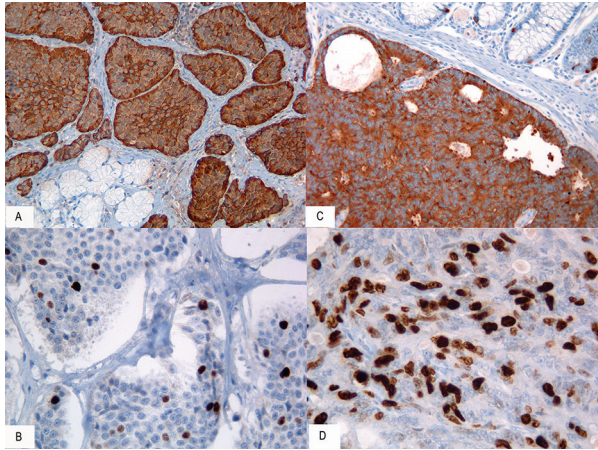

**Figure 2.** Immunohistochemistry: diffuse cytoplasmic reactivity for chromogranin A (A) and for synaptophysin (B). The cellular proliferation index Ki67 shows a nuclear signal: we observe positivity in 7% of neoplastic cells, in a case of NET G2 (B) and in 40% of neoplastic cells, in a NEC (G3).

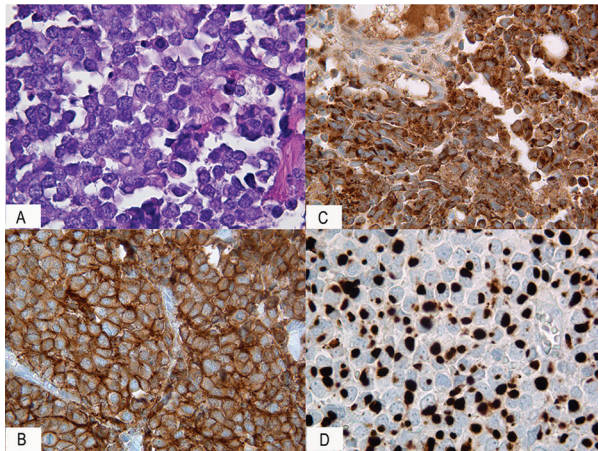

**Figure 3.** Merkel cell carcinoma. Medium sized cells, with a high nucleus/cytoplasm ratio and a solid pattern (A). In this case neoplastic cells are often characterized by intracytoplasmic globules. (H-E stain, 40x). Immunohistochemical evaluation reveals positivity for CD56 (B) and for chromogranin (C) and the typical dot-like reactivity for CK20 (D).

grade of differentiation implies a more pronounced cytologic atypia, an increased mitotic activity, frequent foci of necrosis, and perineural and vascular invasion. Finally, in poorly differentiated neuroendocrine carcinoma, the pattern of growth above described is rarely found.

For the diagnosis of NET immunohistochemical stains with the neuroendocrine markers synaptophysin and chromogranin A (Figures 2A&C, Figure 3) are mandatory (46). CD56 or neural adhesion molecule (NCAM) is the most sensitive neuroendocrine marker and it is preferred in supporting the diagnosis of small cell lung carcinoma, since around 25% of cases are negative

for both synaptophysin and chromogranin (47); however, in other sites it is excluded from the immunohistochemical panel because it lacks specificity.

The existence of immunohistochemical markers as prognosticators is still debated: for pancreatic NET CK19, CD117, CD99, CD44, p27, progesterone receptor (loss) and PTEN (loss) have proven to have adverse prognostic significance (48-55). Infact, progesteron receptor immunoreactivity has been showed to be significantly correlated with the absence of metastasis and lack of invasion into adjacent organs and large vessels (56,57). Clinically important is the performance of immunohistochemistry aimed to determine the primary site for NET presenting with metastases, since treatment options vary by primary location: TTF1 (58,59) is expressed in most pulmonary carcinoids (however, some high grade NEC can aberrantly express it) (55,56); CDX2 (Figure 4) is specific of intestinal, appendiceal and pancreatic origin (58,59,62); Islet 1 and PAX8 are found in pancreatic and rectal NET (63-65).

Sometimes tumors show the combination of different histological types and when both neuroendocrine and non-neuroendocrine components are conspicuous, representing at least 30% of the neoplastic tissue, tumors are classified as mixed exocrine-neuroendocrine carcinomas. The 2010 WHO classification has suggested this new entity, the mixed adenoneuroendocrine carcinoma (MANEC).

## 6. GRADING SYSTEM

The search for a predictor of outcome has been the aim of many important studies concerning NET. Actually the grade has the most relevant role in the classification system, more than the staging does. In thoracic NET (12) the grading system is based on mitotic count and on the presence/absence of necrosis while in the gastrointestinal tract (7), besides the mitotic activity (number of mitotic figures in 10 high-power microscopic fields), a quantitative immunohistochemical evaluation of the Ki67 labeling is performed (Figure 2 B&D). In general, the evaluation of the proliferation rate of the tumor is considered the most reliable predictor of outcome.

Ki67 is a nuclear protein of unknown function that is expressed only during the active phases of the cell cycle, but not in G0. The Ki67 usually correlates with the mitotic count and because a greater proportion of cells are labeled than those in mitosis, Ki67 is easier to quantify than the mitotic rate. The count can be visual (counting the number of positive cells on >2000 neoplastic cells in the most proliferative region-hot spot), can be an “eyeballed” estimate or can be based on digital image analysis. The first technique rests the most reliable and easiest to perform (66). When the mitotic count and the Ki67 are discordant it is recommended to assign the



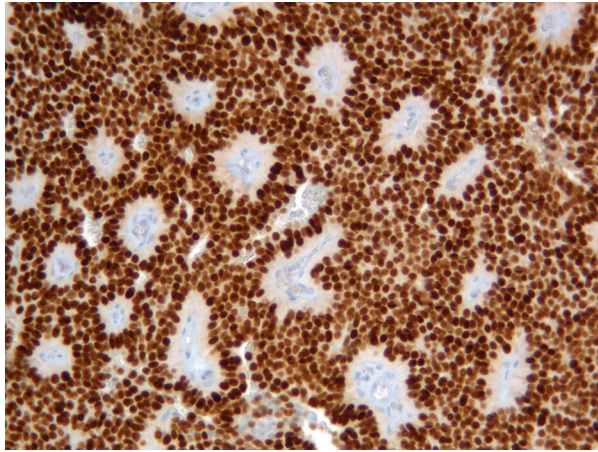

**Figure 4.** CDX2 nuclear positivity is helpful in identifying the primary site of a hepatic metastasis from NET (appendix or pancreas).

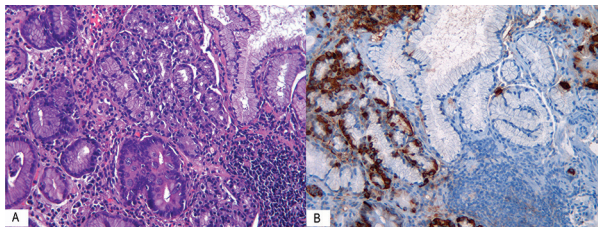

**Figure 5.** Pre-neoplastic lesions: in the context of a chronic atrophic gastritis, with intestinal metaplasia, linear hyperplasia of neuroendocrine cells can be observed (A: H-E stain, 10x; B: chromogranine stain).

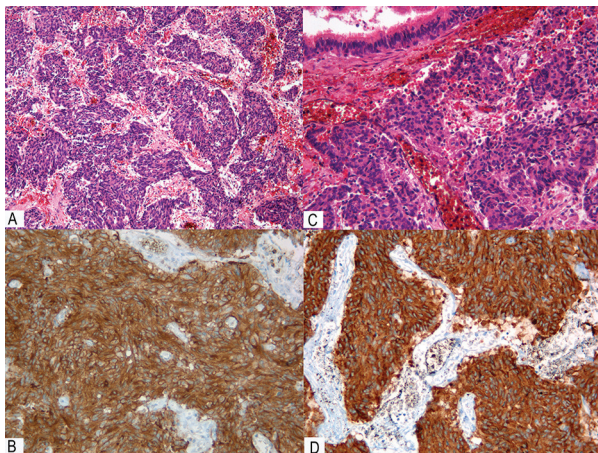

**Figure 6.** Pulmonary carcinoid. A: H-E stain, 20x; C: H-E stain, 40x; immunoreactivity for CD56 (B) and for synaptophysin (D)

higher grade, but specific data justifying this approach do not exist. In a recent study (67), a group of pancreatic NET (G1-G2) has been revalued for the mitotic count and the immunolabeling of Ki67: 33% of mitotic grade 1 were WHO grade 2 by Ki67 proliferative index. Compared with concordant grade 1 tumors, grade discordant tumors

were more likely to have metastasis to lymph nodes and to distant sites and there were few significant differences from tumors that were mitotic grade 2 and either Ki67 grade 1 or 2. This experience strongly suggests the importance of the Ki67 immunohistochemical marker as a prognostic factor. Another pitfall on the evaluation of Ki67 is caused by tumor heterogeneity, especially in well differentiated NET metastatic to the liver: usually the diagnosis is made on an ultrasound guided needle core biopsy which randomly samples the lesion without being targeted to regions that may show a higher proliferative rate. The greatest discrepancy is observed in NET of grade 2 (68,69). Over the course of the disease, the Ki67 Labeling Index in multiple neuroendocrine tumors seems to upgrade to a higher WHO class in a high percentage of cases: this evidence must be taken in consideration for the decision making of monitoring and treatment (70).

The category of neuroendocrine neoplasms of grade 3 includes all those cases in which mitotic index is over 20 figures/10HPF and/or Ki67 is >20%, that means a wide range of morphologic varieties. In order to characterize this large group of neoplasms, it would be desirable to also consider the grade of morphological differentiation, given that well differentiated NEC seem to have a better prognosis than large cell poorly differentiated one (thus excluding small cell carcinoma from NEC) (71). Future classification might consider the possibility of further splitting of G3 category into two subcategories. In another study on G3 NET (72), it was observed that only neuroendocrine carcinomas with a Ki67 index greater than 55% responded to platinum-based chemotherapy, whereas the tumors in the 20-55% range did not respond. This is a hot topic that requires a more consolidated experience with the new classification system (Who 2010), in order to draw conclusions (73).

## 7. PRE-NEOPLASTIC LESIONS

The best way to counteract neoplastic diseases is achieved with an early diagnosis or even acting on precursor lesions. In the context of neuroendocrine neoplasms, very frequently is observed a sequence of cellular changes from hyperplasia to neoplasia, sometimes with the interposition of dysplasia, especially in presence of familial genetic syndromes.

The most fascinating precursor lesions are in the stomach. Gastric NET are divided into three types according to their association with other pathologies: type I, typically associated with autoimmune chronic atrophic gastritis (A-CAG), predominantly involving the corpus-fundus region; type II, associated with MEN-1 and Zollinger-Ellison syndrome; type III, sporadic, unassociated with any other pathology. Among these three typologies, the first two are frequently preceded by precursor enterochromaffin-like cells (ECL) hyperplasia.

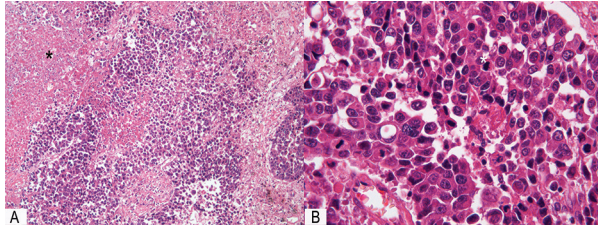

**Figure 7.** Large cell neuroendocrine carcinoma of the lung: the tumor shows areas of necrosis (\* in A) and is composed of large cells with a vesicular nucleus and a conspicuous nucleolus and with a high mitotic activity (\* in B). (A: H-E stain, 20x; B: H-E, 40x).

In the former, the trigger is the loss of parietal cells, consequence of the autoimmune reaction against the gastric mucosa, which causes the achlorhydria and then stimulates antral and duodenal gastrin-production. Gastrin, together with growth factors (TGF $\alpha$  and bFGF) and the antiapoptotic bcl-2 protein, have a trophic effect on ECL cells. In type II gastric NET, the hypergastrinaemia is due to a gastrin-producing NET, developing in the context of MEN-1 syndrome. Whatever the pathogenesis, both types are preceded by a characteristic sequence hyperplasia-dysplasia-neoplasia and often debut in multiple forms (74-77). ECL hyperplasia is the presence of more than 5 cells/gland, at least 2 linear chains/mm (Figure 5) or one micronodule less than 150 $\mu$ m/mm. Enlargement and fusion of micronodules, microinvasion of the lamina propria or nodules associated with newly formed stroma are all features of dysplasia. This last condition is a high risk predictor of developing neoplasia (78,79): the evidence of invasion of the submucosa or a size exceeding 0.5 mm empowers the use of the term neoplasia (microtumors or microcarcinoids, if the nodule measures less than 5 mm).

MEN1 patients usually have a precursor lesion that is typically multifocal G cell and D cell hyperplasia. In the setting of this genetic syndrome, all somatic cells harbor a germline mutation in the MEN1 gene. While LOH (loss of heterozygosity) was not found in precursor lesions, it is detected in approximately 50% of MEN-1 related duodenal G cell NET; in the other cases other forms of mutations are found. Since the morphological aspect of hyperplastic lesions can be indistinguishable from tiny neoplastic one, molecular analysis can be of help in these cases (80).

The concept of preneoplastic neuroendocrine lesions in the lung is really more intricate, firstly because of the different embryologic origin of low grade and high grade lesions and then because central and peripheral tumors seem to have a different biology. The diffuse idiopathic pulmonary neuroendocrine cell hyperplasia (DIPNECH) is an increase in number of individual PNECs (pulmonary neuroendocrine cells) or linear and nodular proliferations that may show bulging

into the bronchial or bronchiolar lumen. When these proliferations break through the basement membrane and invade locally to form extraluminal aggregates of no more than 5mm in diameter, they are called tumorlets; this entity is considered benign even if some metastatic cases have been described (81). PNEC is the first cell originating from the endoderm and takes part to the formation and differentiation of pulmonary epithelium during early developmental stages of the lung. They act as a chemoreceptor and can even form small aggregates termed neuroepithelial bodies, localized within the ciliated respiratory epithelium. DIPNECH is considered a premalignant precursor lesion that can give rise to a peripherally located pulmonary neuroendocrine tumor (12). DIPNECH must be distinguished from reactive PNEC hyperplasia (RPNECH), usually associated with fibroinflammatory pulmonary diseases (82,83).

## 8. MOLECULAR FEATURES OF NET

The increase in the incidence of NET, probably due to the improvement of diagnostic techniques, has been a source of inspiration for the advancement of knowledge about the molecular biology of these tumors.

In general, poorly differentiated, high grade carcinomas, represent aggressive cancers that have a different natural history and response to treatment, compared with well differentiated, low grade NETs, and are very heterogeneous in terms of morphology. Well-differentiated NET can be broadly subclassified as either carcinoid or pancreatic NET which have similar histologic characteristics but different biology and rate of response to therapy: pancreatic NET respond better than carcinoids to most therapeutic agents (84). Most of the information regarding the molecular profile of neuroendocrine tumors concern the pancreatic group; although most of them occur sporadically, they may arise in the context of four hereditary cancer syndromes (Multiple Endocrine Neoplasia type 1-MEN1, von Hippel-Lindau Disease-VHL, Neurofibromatosis Type 1-NF1, Tuberous Sclerosis-TS).

Several observations support the importance of the mTOR pathway in the pathogenesis of NET. mTOR (mammalian target of rapamycin) is an intracellular serine/threonine kinase regulating key cell functions involved in cell survival, proliferation and metabolism (85,86). It interacts with several proteins to form 2 multiprotein complexes (mTORC1 and mTORC2). When activated by growth factors and nutrients, mTORC1 phosphorylates the translational regulators of eukaryotic initiation factor 4E(eIF4E) binding protein 1 (4E-BP1) and S6 kinase1 (S6K1). These events lead to cell proliferation by promoting translation of specific mRNAs encoding proteins, regulating cell-cycle progression, angiogenesis, energy metabolism, and metastasis. Less is known about mTORC2. It also responds to growth factors signals



and, when active, mTORC2 regulates cell survival, cytoskeletal remodeling, and cell migration. It also serves to regulate the PI3K/AKT pathway via phosphorylation and activation of Akt. mTORC2 is not sensitive to rapamycin (87). mTOR is linked to the PI3K-Akt pathway by the tuberous sclerosis proteins TSC1 and TSC2, which act as a heterodimer that negatively regulates mTOR signaling. In response to insulin and other growth factors, TSC2 is phosphorylated and inactivated by Akt, which then leads to mTOR activation (88).

The link between NET and mTOR is explained by the fact that the familial cancer syndromes, previously appointed, are due to mutations in genes encoding proteins that lie upstream from mTOR (89). NF1 encodes the protein neurofibromin, which regulates TSC1 and TSC2: its loss leads to constitutive activation of mTOR and is associated with NET involving the ampulla of Vater and duodenum (90). Loss of function of TSC1 and TSC2 leads to mTOR activation in patients with tuberous sclerosis, which has been associated with pancreatic NET (91). Furthermore, whole exome sequencing analysis of sporadic pancreatic NET has identified somatic mutations in genes involved in the mTOR pathway, including PTEN, TS2, and PIK3CA, in 15% of cases (92). The knowledge of the involvement of this signaling pathway has resulted in the recent approval of a new therapy for pancreatic NET, i.e. the oral mTOR inhibitor (everolimus).

The exome sequencing approach identified, among patients with sporadic pancreatic NET, besides the mTOR pathway, other 2 key groups of somatic mutations, involving, respectively MEN1 and DAXX/ATRX: 45% have somatic inactivating mutations in MEN-1, which encodes menin, a component of a histone methyltransferase complex and 40% have mutations in genes encoding either of the two subunits of a transcription/chromatin remodeling complex consisting of DAXX (death-domain associated protein) and ATRX (alpha thalassemia/mental retardation syndrome X-linked). Clinically, these mutations seem to be associated with a better prognosis.

Recent evidences indicate that microRNA (93) contribute to tumor development and progression and may have diagnostic and prognostic value in several human malignancies: an investigation of global microRNA expression patterns in normal pancreas, pancreatic NET and acinar cell carcinoma showed that endocrine tumors are different from both the normal and exocrine tumors, suggesting that a specific set of microRNA is involved in NET tumorigenesis; they also showed that the overexpression of miRNA 21 is strongly associated with both a high Ki-67 proliferation index and the presence of liver metastasis. This finding may be useful in distinguishing tumors with different clinical behavior.

Bronchial carcinoids still lack of an effective treatment. Recently, *in vitro* studies (94) established

that 62% of human bronchial carcinoids primary cultures respond to treatment with everolimus with a significant reduction in cell viability paralleled by apoptosis activation and that the novel PI3K/mTOR inhibitor NVB-BEZ235 is twice as potent as everolimus; this indicates that PI3K pathway plays an important role in the regulation of the proliferation of bronchial carcinoid cells. Knowledge regarding the biology of neuroendocrine tumors lies in a time of great revolution. Several working groups are considering the possibility of introducing the Ki67 value as a prognostic marker with cutoffs specifically generated for lung neuroendocrine tumors (95). All of these tumors have a common denominator, that is aderegulation of cell proliferation: this is why Ki67 turned-out to be a prognostic factor (96). However, comparative genomic hybridization studies and gene-expression profiling data reinforce the hypothesis that the carcinoids are biologically different from neuroendocrine carcinomas of the lung. Furthermore, a precursor lesion (DIPNECH) has only been observed in association with carcinoids and the occurrence of mixed tumors exclusively comprising high grade NE carcinomas also supports a different carcinogenesis for these tumors (83).

## 9. REFERENCES

1. L. Insabato, M. Del Basso De Caro, E. Caramanna, G. De Rosa: Pathology of neuroendocrine tumours. *Front Biosci* (Landmark Ed.)14, 4712-8 (2009)  
No DOI Found
2. G.Kloppel: Oberndorfer and his successors: from carcinoid to neuroendocrine carcinoma. *Endocr Pathol* 18, 141-144 (2007)  
DOI: 10.1007/s12022-007-0021-9
3. A.Gosset, P.Masson: Le tumeurs endocrines de l'appendice. *Press Med* 22, 237-240 (1914)  
No DOI Found
4. F.Feyrter: Uber die these von den peripheren endokrinen drusen. *Wien Z Innere Med Grenzgeb* 10, 9-36 (1946)  
No DOI Found
5. A.G.E. Pearse: The cytochemistry and ultrastructure of polypeptide hormone-producing cells of the APUD series and the embryologic, physiologic and pathologic implications of the concepts. *J Histochem Cytochem* 17, 303-313 (1969)  
DOI: 10.1177/17.5.303
6. R.Day, M.Salzet: The neuroendocrine phenotype, cellular plasticity, and the search for genetic switches: redefining the diffuse neuroendocrine system. *Neuro Endocrinol*

- Lett* 23, 379-384 (2002)  
No DOI Found
7. G. Rindi, R. Arnold, FT. Bosman, C.Capella, DS. Klimstra, G. Kloppel, P. Komminoth, E.Solcia. Nomenclature and classification of neuroendocrine neoplasms of the digestive system. In: WHO classification of tumors of the digestive system. Eds: FT Bosman, F Carneiro, RH. Hruban, ND. Theise,Lyon: IARC Press (2010)  
No DOI Found
  8. C. Capella, E. Solcia, LH Sobin, R. Arnold. Endocrine tumours of the small intestine. In: World Health Organization Classification of Tumours. Pathology and genetics of tumours of the digestive system. Eds: SR. Hamilton, LA. Aaltonen, Lyon: IARC Press (2000)  
No DOI Found
  9. C. Capella, E. Solcia, LH. Sobin, R.Arnold. Endocrine tumours of the colon and rectum. In: World Health Organization Classification of Tumours. Pathology and genetics of tumours of the digestive system. Eds: SR. Hamilton, LA. Aaltonen, Lyon: IARC Press (2000)  
No DOI Found
  10. PU Heitz, P. Komminoth, A Perren, DS Klimstra, Y. Dayal. Pancreatic endocrine tumours: introduction. In: World Health Organization Classification of Tumours. Pathology and Genetics of Tumours of Endocrine Organs. Eds: RA. DeLellis, RV. Loyd, PU. Heitz, C. Eng, Lyon: IARC Press (2004)  
No DOI Found
  11. G Kloppel, A Perren, PU. Heitz. The gastroenteropancreatic neuroendocrine cell system and its tumors: the WHO classification. *Ann N Y Acad Sci* 1014, 13-27 (2004)  
DOI: 10.1196/annals.1294.002
  12. W D. Travis. The concept of pulmonary neuroendocrine tumours. In: World Health Organization Classification of Tumours. Pathology and Genetics of Tumours of the Lung, Pleura, Thymus and Heart. Eds: WD Travis, E. Brambilla, H K. Muller-Hermelink, CC. Harris, Lyon: IARC Press (2004)  
No DOI Found
  13. DR. Swarts, RJ. van Suylen, MA. den Bakker, MF. van Oosterhout, FB. Thunnissen, M. Volante, AM. Dingemans, MR. Scheltinga, GP. Bootsma, HM. Pouwels, BE. van den Borne, FC. Ramaekers, EJ. Speel. Interobserver variability for the WHO classification of pulmonary carcinoids. *Am J Surg Pathol* 38(10), 1429-36 (2014)  
DOI: 10.1097/PAS.0000000000000300
  14. H. Sethi, M. Madanur, P. Srinivasan, B. Portmann, N. Heaton, M. Rela. Non functioning well-differentiated neuroendocrine tumor of the extrahepatic bile duct: an unusual suspect? *Hepatobiliary Pancreat Dis Int* 6, 549-552 (2007)  
No DOI Found
  15. DE. Hansel, JI Epstein, E. Berbesu, SW. Fine, RH. Young, JC. Cheville. Renal carcinoid tumor: a clinicopathologic study of 21 cases. *Am J Surg Pathol* 131, 1539-1544 (2007)  
DOI: 10.1097/PAS.0b013e318042d596
  16. M. Mascolo, V. Altieri, C. Mignogna, G. Napodano, G. De Rosa, L. Insabato. Calcitonin-producing well differentiated neuroendocrine carcinoma (carcinoid tumor) of the urinary bladder: case report. *BMC Cancer* 5, 88-91 (2005)  
DOI: 10.1186/1471-2407-5-88
  17. L. Insabato, G. De Rosa, LM. Terracciano, G. Lupoli, D. Montedoro, C. Ravetto. A calcitonin- producing neuroendocrine tumor of the larynx: a case report. *Tumori* 79, 227-230 (1993)  
No DOI Found
  18. M. Capelli, G. Bertino, C. Morbini, C. Villa, S. Zorzi, M. Benazzo. Neuroendocrine carcinomas of the upper airways: a small case series with histopathological considerations. *Tumori* 93, 499-503 (2007)  
No DOI Found
  19. SR. Lakhani, IO. Ellis, SJ. Schnitt, PH. Tan, MJ. van de Vijver. WHO Classification of Tumours of the breast. Lyon: IARC (2012)  
No DOI Found
  20. CA. Koch, N. Azumi, MA. Furlong, RC. Jha, TE. Kehoe, CH. Trowbridge, MT. O'Dorisio, GP. Chrousos, SC. Clement. Carcinoid syndrome Caused by an Atypical Carcinoid of the Uterine cervix. *J Clin Endocrinol Met* 84, 4209-4213 (1999)  
DOI: 10.1210/jcem.84.11.6126
  21. Z. Bing, L. Levine, JA. Lucci, SS. Hatch, MA. Eltorky. Primary Small Cell Neuroendocrine Carcinoma of the Vagina: A Clinicopathologic Study. *Arch Pathol Lab Med* 128,

- 857-862 (2004)  
No DOI Found
22. P. Dursun, MC. Salman, C. Taskiran, A. Usubutun, A. Ayhan. Primary neuroendocrine carcinoma of the fallopian tube: A case report. *AM J Obst Gynecol* 190, 568-571 (2004)  
DOI: 10.1016/j.ajog.2003.07.030
23. K. Behnam, D. Kabus, M. Behnam. Primary ovarian undifferentiated non-small cell carcinoma, neuroendocrine type. *Gynecol Oncol* 92, 372-375 (2004)  
DOI: 10.1016/j.ygyno.2003.09.031
24. P.A. Abrahamsson. Neuroendocrine cells in tumor growth of the prostate. *Endocr Relat Cancer* 6, 503-519 (1999)  
DOI: 10.1677/erc.0.0060503
25. M.G. Weaver, F.W. Abdul-Karin, J.R. Srigley: Paneth cell-like change and small cell carcinoma of the prostate. Two divergent forms of prostatic neuroendocrine differentiation. *Am J Surg Pathol* 16, 1013-1016 (1992)  
DOI: 10.1097/00000478-199210000-00013
26. F. Abbas, F. Civanto, P. Benedetto, MS. Soloway. Small cell carcinoma of the bladder and prostate. *Urology* 46, 617-30 (1995).  
DOI: 10.1016/S0090-4295(99)80290-8
27. TL. Randolph, MB. Amin, JY. Ro, AG. Ayala. Histologic variants of adenocarcinoma and other carcinomas of prostate: pathologic criteria and clinical significance. *Mod Pathol* 10, 612-29 (1997)
28. PA. Abrahamsson. Neuroendocrine differentiation in prostate cancer. *Prostate* 39, 135-48 (1999)  
DOI: 10.1002/(SICI)1097-0045(19990501)39:2%3C135::AID-PROS9%3E3.0.CO;2-S
29. H. Bonkhoff. Neuroendocrine cells in benign and malignant prostate tissue: morphogenesis, proliferation, and androgen receptor status. *Prostate Suppl* 8, 18-22 (1998)  
DOI:10.1002/(SICI)1097-0045(1998)8+<18:AID-PROS4>3.0.CO;2-C  
DOI:10.1002/(SICI)1097-0045(1998)8+<18:AID-PROS4>3.3.CO;2-3
30. Y. Miyoshi, H. Uemura, K. Kitami, Y. Satomi, Y. Kubota, M. Hosaka. Neuroendocrine differentiated small cell carcinoma presenting as recurrent prostate cancer after androgen deprivation therapy. *BJU Int* 88, 982-3 (2001)  
DOI: 10.1046/j.1464-4096.2001.00936.x
31. M. Tanaka, Y. Suzuki, K. Takaoka, N. Suzuki, S. Murakami, O. Matsuzaki, J. Shimazaki. Progression of prostate cancer to neuroendocrine cell tumor. *Int J Urol* 8, 431-436 (2001)  
DOI: 10.1046/j.1442-2042.2001.00347.x
32. CN. Papandreou, DD. Daliani, PF. Thall, SM. Tu, X. Wang, A. Reyes, P. Troncoso, CJ Logothetis. Results of a phase II study with doxorubicin, etoposide, and cisplatin in patients with fully characterized small-cell carcinoma of the prostate. *J Clin Oncol* 20, 3072-80 (2002).  
DOI: 10.1200/JCO.2002.12.065
33. ME. Spieth, YG. Lin, TT. Nguyen. Diagnosing and treating small-cell carcinomas of prostatic origin. *Clin Nucl Med* 27, 11-7 (2002)  
DOI: 10.1097/00003072-200201000-00003
34. IM. Modlin, MD. Shapiro, M. Kidd. An analysis of rare carcinoid tumors: clarifying these clinical conundrums. *World J Surg* 29, 92-101(2005)  
DOI: 10.1007/s00268-004-7443-z
35. C-K. Tang, C. Toker. Trabecular carcinoma of the skin. An ultrastructural study. *Cancer* 42, 2311-2321 (1978)  
DOI: 10.1002/1097-0142(197811)42:5<2311::AID-CNCR2820420531>3.0.CO;2-L
36. EG. Silva, B. Mackay, H. Goepfert, MA. Burgess, RS. Fields. Endocrine carcinoma of the skin (Merkel cell carcinoma). *Pathol Annu* 19, 1-30 (1984)
37. MP. Pulitzer, BD. Amin, KJ. Busam. Merkel cell carcinoma: review. *Adv Ant Pathol* 16, 135-144 (2009)  
DOI: 10.1097/PAP.0b013e3181a12f5a
38. H. Goepfert, D. Remmler, E. Silva, B. Wheeler. Merkel cell carcinoma (endocrine carcinoma of the skin) of the head and neck. *Arch Otolaryngol* 110, 707-712 (1984)  
DOI:10.1001/archotol.1984.00800370009002
39. H. Takenaka, S. Kishimoto, R. Shibagaki, M. Nagura, H. Yasumo. Merkel cell carcinoma with partial spontaneous regression: an immunohistochemical, ultrastructural, and TUNEL labeling study. *Am J Dermatopathol* 19, 614-618 (1998)  
DOI: 10.1097/00000372-199712000-00012
40. V. Eusebi, C. Capella, A. Cossu, J. Rosai. Neuroendocrine carcinoma within lymph nodes in the absence of a primary tumor, with



- special reference to Merkel cell carcinoma. *Am J Surg Pathol* 16, 658-666 (1992)  
DOI: 10.1097/00000478-199207000-00004
41. G. Pettinato, A. De Chiara, L. Insabato, P. Angrisani, J. Saurel, JL. Monard, V. Ruocco, F. Quarto. Neuroendocrine (Merkel Cell) Tumor of the skin: Fine-needle aspiration cytology, histology, electron microscopy and immunohistochemistry of 12 cases. *Appl Pathol* 6, 17-27 (1988)  
No DOI Found
42. H. Feng, M. Shuda, Y. Chang, PS. Moore. Clonal integration of a polyomavirus in human Merkel cell carcinoma. *Science* 319, 1096-1100 (2008)  
DOI: 10.1126/science.1152586
43. A. Mogha, A. Fautrel, N. Mouchet, N. Guo, S. Corre, H. Adamski, E. Watier, L. Misery, MD. Galibert. Merkel cell polyomavirus small T antigen mRNA level is increased following *in vivo* UV-radiation. *Plos one* 5, Issue 7 (2010)  
DOI: 10.1371/journal.pone.0011423
44. AS. Moshiri, P. Nghiem. Milestones in the staging, classification, and biology of Merkel cell carcinoma. *J Natl Compr Canc Netw* 12, Issue 9 1255-62 (2014)  
No DOI Found
45. BD. Lemos, BE. Storer, JG. Iyer, JL. Phillips, CK. Bichakjian, LC. Fang, TM. Johnson, NJ. Liegeois-Kwon, CC. Otley, KG. Paulson, MI. Ross, SS. Yu, NC. Zeitouni, DR. Byrd, VK. Sondak, JE. Gershenwald, AJ. Sober, P. Nghiem. Pathologic nodal evaluation improves prognostic accuracy in Merkel cell carcinoma: analysis of 5823 cases as the basis of the first consensus staging system. *J Am Acad Dermatol* 63, Issue 5, 751-61 (2010)  
DOI: 10.1016/j.jaad.2010.02.056
46. RV. Lloyd. Practical markers used in the diagnosis of neuroendocrine tumors. *Endocr Pathol* 14, 293-301 (2003)  
DOI: 10.1385/EP:14:4:293
47. K. Hiroshima, A. Iyoda, T. Shida, K. Shibuya, T. Iizasa, H. Kishi, T. Tanizawa, T. Fujisawa, Y. Nakatani. Distinction of pulmonary large cell neuroendocrine carcinoma from small cell lung carcinoma: a morphological, immunohistochemical, and molecular analysis. *Mod Pathol* 19, Issue 10, 1358-1368 (2006)  
DOI: 10.1038/modpathol.3800659
48. S. La Rosa, E. Rigoli, S. Uccella, R. Novario, C. Capella. Prognostic and biological significance of cytokeratin 19 in pancreatic endocrine tumours. *Histopathology* 50, 597-606 (2007)  
DOI: 10.1111/j.1365-2559.2007.02662.x
49. A. Ali, S. Serra, SL. Asa, R. Chetty. The predictive value of CK19 and CD99 in pancreatic endocrine tumors. *Am J Surg Pathol* 30, 1588-94 (2006)  
DOI: 10.1097/01.pas.0000213309.51553.01
50. A. Goto, T. Niki, Y. Terado, J. Fukushima, M. Fukayama. Prevalence of CD99 protein expression in pancreatic endocrine tumors (PETs). *Histopathology* 45, 384-92 (2004)  
DOI: 10.1111/j.1365-2559.2004.01967.x
51. A. Chaudry, A. Gobl, B. Eriksson, B. Skogseid, K. Oberg. Different splice variants of CD44 are expressed in gastrinomas but not in other subtypes of endocrine pancreatic tumors. *Cancer Res* 54, 981-6 (1994)  
No DOI Found
52. A. Rahman, A. Maitra, R. Ashfaq, CJ. Yeo, JL. Cameron, DE. Hansel. Loss of p27 nuclear expression in a prognostically favorable subset of well differentiated pancreatic endocrine neoplasms. *Am J Clin Pathol* 120: 685-90 (2003)  
DOI: 10.1309/LPJBGRGX95KRY3G3
53. G. Pelosi, E. Bresaola, G. Bogina, F. Pasini, S. Rodella, P. Castelli, C. Iacono, G. Serio, G. Zamboni. Endocrine tumors of the pancreas: Ki67 immunoreactivity on paraffin sections is an independent predictor for malignancy: a comparative study with proliferating-cell nuclear antigen and progesterone receptor protein immunostaining, mitotic index, and other clinicopathologic variables. *Hum Pathol* 27, 1124-34 (1996)  
DOI: 10.1016/S0046-8177(96)90303-2
54. M. Krausch, A. Raffel, M. Anlauf, Schott M, H. Willenberg, N. Lehwald, D. Hafner, K. Cupisti, CF. Eisenberger, WT. Knoefel. Loss of PTEN expression in neuroendocrine pancreatic tumors. *Horm Metab Res*. 43, 865-71 (2011)  
DOI: 10.1055/s-0031-1291333
55. V. Deshpande, C. Fernandez-del Castillo, A. Muzikansky, A. Deshpande, L. Zukerberg, AL. Warshaw, GY. Lauwers. Cytokeratin 19 is a powerful predictor of survival in pancreatic endocrine tumors. *Am J Surg Pathol* 28: 1145-53 (2004)  
DOI: 10.1097/01.pas.0000135525.11566.b4

56. G. Viale, C. Doglioni, M. Gambacorta, G. Zamboni, G. Coggi, C. Bordi. Progesterone receptor immunoreactivity in pancreatic endocrine tumors: an immunocytochemical study of 156 neuroendocrine tumors of the pancreas, gastrointestinal and respiratory tracts, and skin. *Cancer* 70(9), 2268–2277 (1992)  
DOI: 10.1002/1097-0142(19921101)70:9<2268::AID-CNCR 2820700910>3.0.CO;2-X
57. T. Arnason, HL. Sapp, PJ. Barnes, M. Drewniak, M. Abdoell, D. Rayson. Immunohistochemical expression and prognostic value of ER, PR and HER2/neu in pancreatic and small intestinal neuroendocrine tumors. *Neuroendocrinology* 93(4), 249–528 (2011)  
DOI: 10.1159/000326820
58. A. Saqi, D. Alexis, F. Remotti, G. Bhagat. Usefulness of CDX2 and TTF-1 in differentiating gastrointestinal from pulmonary carcinoids. *Am J Clin Pathol* 123, 394–404 (2005)  
DOI: 10.1309/UKN6PVRKXHG422DA
59. Srivastava A, Hornick JL. Immunohistochemical staining for CDX-2, PDX-1, NESP55, and TTF-1 can help distinguishing gastrointestinal carcinoid tumors from pancreatic endocrine and pulmonary carcinoids. *Am J Surg Pathol* 33, 626–32 (2009)  
DOI: 10.1097/PAS.0b013e31818d7d8b
60. J. Shia, LH. Tang, MR. Weiser, B. Brenner, NV. Adsay, EB. Stelow, LB. Saltz, J. Qin, R. Landmann, GD. Leonard, D. Dhall, L. Temple, JG. Guillem, PB. Paty, D. Kelsen, WD. Wong, DS. Klimstra. Is non small cell type high grade neuroendocrine carcinoma of the tubular gastrointestinal tract a distinct disease entity? *Am J Surg Pathol* 32, 719–31 (2008)  
DOI: 10.1097/PAS.0b013e318159371c
61. W. Cheuk, MY. Kwan, S. Suster, JK. Chan. Immunostaining for thyroid transcription factor 1 and cytokeratin 20 aids the distinction of small cell carcinoma from Merkel cell carcinoma, but not pulmonary from extrapulmonary small cell carcinomas. *Arch Pathol Lab Med* 125, 228–31 (2001)  
No DOI Found
62. IM. Jaffe, M. Rahmani, MG. Singhal, M. Younes. Expression of the intestinal transcription factor CDX2 in carcinoid tumors is a marker of midgut origin. *Arch Pathol Lab Med* 130, 1522–6 (2006)  
No DOI Found
63. AM. Schmitt, F. Riniker, M. Anlauf, S. Schmid, A. Soltermann, H. Moch, PU. Heitz, G. Klöppel, P. Komminoth, A. Perren. Islet 1 (Isl1) expression is a reliable marker for pancreatic endocrine tumors and their metastases. *Am J Surg Pathol* 32, 420–5 (2008)  
DOI: 10.1097/PAS.0b013e318158a397
64. J. Koo, RB. Mertens, JM. Mirocha, HL. Wang, D. Dhall. Value of Islet 1 and PAX8 in identifying metastatic neuroendocrine tumors of pancreatic origin. *Mod Pathol* 25, 893–901 (2012)  
DOI: 10.1038/modpathol.2012.34
65. PI. Lorenzo, CM. Jimenez Moreno, I. Delgado, N. Cobo-Vuilleumier, R. Meier, L. Gomez-Izquierdo, T. Berney, R. Garcia-Carbonero, A. Rojas, BR. Gauthier. Immunohistochemical assessment of Pax8 expression during pancreatic islet development and in human neuroendocrine tumors. *Histochem Cell Biol* 136, 595–607 (2011)  
DOI: 10.1007/s00418-011-0866-3
66. LH. Tang, M. Gonen, C. Hedvat, IM. Modlin, DS. Klimstra. Objective quantification of the Ki67 proliferative index in neuroendocrine tumors of the gastroenteropancreatic system: a comparison of digital image analysis with manual methods. *Am J Surg Pathol* 36, 1761–70 (2012)  
DOI: 10.1097/PAS.0b013e318263207c
67. CM. McCall, C. Shi, TC. Cornish, DS. Klimstra, LH. Tang, O. Basturk, LJ. Mun, TA. Ellison, CL. Wolfgang, MA. Choti, RD. Schulick, BH. Edil, RH. Hruban. Grading of well-differentiated pancreatic neuroendocrine tumors is improved by the inclusion of both Ki67 proliferative index and mitotic rate. *Am J Surg Pathol* 37(11), 1671–7 (2013)  
DOI: 10.1097/PAS.0000000000000089
68. Z. Yang, LH. Tang, M. Gonen, DS. Klimstra. Effect of tumor heterogeneity on the assessment of Ki67 labeling index in well-differentiated neuroendocrine tumors metastatic to the liver: implications for prognostic stratification. *Am J Surg Pathol* 35, 853–60 (2011)  
DOI: 10.1097/PAS.0b013e31821a0696
69. Z. Yang, LH. Tang, DS. Klimstra. How many needle core biopsies are needed to comfortably

- predict the histologic grade of metastatic well differentiated neuroendocrine tumors to the liver? *Mod Pathol*. 2012; 25: 426A.  
No DOI Found
70. L. Tang, J. Shia, E. Vakiani, *et al*. High grade trasformation of differentiated neuroendocrine neoplasms (NENs) of the enteropancreatic system- a unique entity distinct from de novo high grade neuroendocrine carcinoma (HGNECa) in pathogenesis and clinical behavior. *Mod Pathology*. 2008; 21: 137A.  
No DOI Found
71. FL. Velayoudom- Céphise, P. Duvallard, L. Foucan, J. Hadoux, CN. Chougnet, S. Leboulleux, D. Malka, J. Guigay, D. Goere, T. Debaere, C. Caramella, M. Schlumberger, D. Planchard, D. Elias, M. Ducreux, JY. Scoazec, E. Baudin. Are G3 ENETS neuroendocrine neoplasms heterogeneous? *End-Relat Cancer* 29, 649-657 (2013).  
No DOI Found
72. H. Sorbye, S. Welin, SW. Langer, LW. Vestermark, N. Holt, P. Osterlund, S. Dueland, E. Hofslí, M. G. Guren, MG. Guren, K. Ohrling, E. Birkemeyer, E. Thiis-Evensen, M. Biagini, H. Gronbaek, L. M. Soveri, I. H. Olsen, B. Federspiel, J. Assmus, E. T. Janson, U. Knigge. Predictive and prognostic factors for treatment and survival in 305 patients with advanced gastrointestinal poorly differentiated neuroendocrine carcinoma: the NORDIC NEC study. *J Clin Oncol* 30 (2012)  
No DOI Found
73. DS. Klimstra. Pathology Reporting of Neuroendocrine Tumors: Essential Elements for Accurate Diagnosis, Classification, and Staging. *Seminars in Oncology* 40, 23-36 (2013)  
DOI: 10.1053/j.seminoncol.2012.11.001
74. G. Rindi. Clinicopathologic aspects of gastric neuroendocrine tumors. *Am J Surg Pathol* 19, Suppl 1, S20-9 (1995)  
No DOI Found
75. G. Rindi, C. Bordi, S. Rappel, S. La Rosa, M. Stolte, E. Solcia. Gastric carcinoids and neuroendocrine carcinomas: pathogenesis, pathology, and behavior. *World J Surg* 20(2), 168-72 (1996)  
DOI: 10.1007/s002689900026
76. G. Delle Fave, M. Marignani, VD. Corleto, S. Angeletti, G. D'Ambra, G. Ferraro, T. D'Adda, C. Azzoni, RT. Jensen, B. Annibale, C. Bordi. Progression of gastric enterochromaffin-like cells growth in Zollinger-Ellison syndrome and atrophic body gastritis patients. *Dig Liver Dis* 34(4), 270-8 (2002)  
DOI: 10.1016/S1590-8658(02)80147-5
77. G. Klöppel, M. Anlauf, A. Perren. Endocrine precursor lesions of gastroenteropancreatic neuroendocrine tumors. *Endocr Pathol* 18(3), 150-5(2007)  
DOI: 10.1007/s12022-007-0025-5
78. B. Annibale, C. Azzoni, VD. Corleto, E. Di Giulio, P. Caruana, G. D'Ambra, C. Bordi, G. Delle Fave. Atrophic body gastritis patients with enterochromaffin-like cell dysplasia are at increased risk for the development of type I gastric carcinoid. *Eur J Gastroenterol Hepatol* 13(12), 1449-56 (2001)  
DOI: 10.1097/00042737-200112000-00008
79. A. Vanoli, S. La Rosa, O. Luinetti, C. Klersy, R. Manca, C. Alvisi, S. Rossi, E. Trespi, A. Zangrandi, F. Sessa, C. Capella, E. Solcia. Histologic changes in type A chronic atrophic gastritis indicating increased risk of neuroendocrine tumor development: the predictive role of dysplastic and severely hyperplastic enterochromaffin-like cell lesions. *Hum Pathol* 44(9), 1827-37 (2013)  
DOI: 10.1016/j.humpath.2013.02.005
80. M. Anlauf, N. Garbrecht, J. Bauersfeld, A. Schmitt, T. Henopp, P. Komminoth, PU. Heitz, A. Perren, G. Klöppel. Hereditary neuroendocrine tumors of the gastroenteropancreatic system. *Virchows Arch* 451, Suppl 1, S29-38 (2007)  
DOI: 10.1007/s00428-007-0450-3
81. DH. Hausman, RB. Weimann. Pulmonary tumorlet with hilar lymph node metastasis. Report of a case. *Cancer* 20(9), 1515-9 (1967)  
DOI: 10.1002/1097-0142(196709) 20:9<1515::AID-CNCR2820200919>3.0.CO;2-0
82. DR. Swarts, FC. Ramaekers, EJ. Speel. Molecular and cellular biology of neuroendocrine lung tumors: evidence for separate biological entities. *Biochim Biophys Acta* 1826(2), 255-71(2012)  
DOI: 10.1016/j.bbcan.2012.05.001
83. JR. Gosney, IJ. Williams, AR. Dodson, CS. Foster. Morphology and antigen expression profile of pulmonary neuroendocrine cells in reactive proliferations and diffuse idiopathic



- pulmonary neuroendocrine cell hyperplasia (DIPNECH). *Histopathology* 59(4), 751-62(2011)  
DOI: 10.1111/j.1365-2559.2011.03992.x
84. J. Chan, and M. Kulke. Targeting the mTOR Signaling Pathway in Neuroendocrine Tumors. *Curr Treat Options Oncol* 15(3), 365–379 (2014)  
DOI: 10.1007/s11864-014-0294-4  
PMid:25092520 PMCID:PMC4147239
85. XM.Ma, J. Blenis. Molecular mechanisms of mTOR-mediated translational control. *Nat Rev Mol Cell Biol* 10, 307-18 (2009)  
DOI: 10.1038/nrm2672
86. S.Wullschleger, R. Loewith, MN. Hall. TOR signaling in growth and metabolism. *Cell*. 10,124(3):471-84 (2006)  
No DOI Found
87. E. Jacinto, R. Loewith, A. Schmidt, S.Lin, MA. Rüegg, A. Hall, MN. Hall. Mammalian TOR complex 2 controls the actin cytoskeleton and is rapamycin insensitive. *Nat Cell Biol* 6(11), 1122-8 (2004)  
DOI: 10.1038/ncb1183
88. CJ.Potter, LG. Pedraza, T. Xu. Akt regulates growth by directly phosphorylating Tsc2. *Nat Cell Biol* 4(9),658-65 (2002)  
DOI: 10.1038/ncb840
89. LF.Starker, T. Carling. Molecular genetics of gastroenteropancreatic neuroendocrine tumors. *Curr Opin Oncol* 21(1),29-33 (2009)  
DOI: 10.1097/CCO.0b013e328319ea7b
90. CM.Johannessen, EE. Reczek, MF. James, H. Brems, E. Legius, K. Cichowski.The NF1 tumor suppressor critically regulates TSC2 and mTOR. *Proc Natl Acad Sci USA* 14, 8573-8 (2005)  
DOI: 10.1073/pnas.0503224102
91. K.Öberg. The genetics of neuroendocrine tumors. *Semin Oncol* 40(1), 37-44 (2013)  
DOI: 10.1053/j.seminoncol.2012.11.005
92. Y.Jiao, C. Shi, BH. Edil, RF. de Wilde, DS. Klimstra, A.Maitra, RD. Schulick, LH. Tang, CL. Wolfgang, MA. Choti, VE. Velculescu, LA. Jr Diaz, B. Vogelstein, KW. Kinzler, RH. Hruban, N. Papadopoulos. DAXX/ATRX, MEN1, and mTOR pathway genes are frequently altered in pancreatic neuroendocrine tumors. *Science* 331, 1199-203 (2011)  
DOI: 10.1126/science.1200609
93. C.Roldo, E. Missiaglia, JP. Hagan, M.Falconi, P. Capelli, S. Bersani, GA. Calin, S. Volinia, CG. Liu, A. Scarpa, CM. Croce. MicroRNA expression abnormalities in pancreatic endocrine and acinar tumors are associated with distinctive pathologic features and clinical behavior. *J Clin Oncol* 10, 4677-84 (2006)  
DOI: 10.1200/JCO.2005.05.5194
94. T.Gagliano, M. Bellio, E. Gentilin,D.Molè, F. Tagliati, M. Schiavon, NG. Cavallero, LG. Andriolo, MR. Ambrosio, F. Rea, E. Degli Uberti, MC. Zatelli. mTOR, p70S6K, AKT, and ERK1/2 levels predict sensitivity to mTOR and PI3K/mTOR inhibitors in human bronchial carcinoids. *Endocr Relat Cancer* 24, 463-75 (2013)  
DOI: 10.1530/ERC-13-0042
95. G.Rindi, C. Klersy, F. Inzani, G. Fellegara, L. Ampollini, A. Ardizzone, N. Campanini, P. Carbognani, TM. De Pas, D. Galetta, PL. Granone, L. Righi, M. Rusca, L. Spaggiari, M. Tiseo, G. Viale, M. Volante, M. Papotti, G. Pelosi.Grading the neuroendocrine tumors of the lung: an evidence-based proposal. *Endocr Relat Cancer* 16, 1-16 (2013)  
DOI: 10.1530/ERC-13-0246
96. G. Pelosi, M. Papotti, G. Rindi, A. Scarpa. Unraveling tumor grading and genomic landscape in lung neuroendocrine tumors. *Endocr Pathol* 25,151-64 (2014)  
DOI: 10.1007/s12022-014-9320-0

**Key Words:** neuroendocrine, Ki67, pre-neoplastic lesions

**Send correspondence to:** Luigi Insabato, Dept of Advanced Biomedical Sciences, Federico II University of Naples, Via Pansini 5, 80131 Naples, Italy, Tel: +390817463442, Fax:- +390817463475, E-mail g.insabato@gmail.com