

## Rapid Report

# A meta-analysis of case studies and clinical characteristics of hypertrophic olivary degeneration secondary to brainstem infarction

Yi-Lin Wang<sup>1</sup>, Yan Gao<sup>1</sup>, Ping-Ping He<sup>1</sup>, Jiang-Ning Yin<sup>1</sup>, Ruo-Fei Dong<sup>1</sup>, Xin Li<sup>1</sup>, Yu Fu<sup>1</sup> and Hong Zhang<sup>1,\*</sup>

<sup>1</sup>Department of Neurology, Shengjing Hospital of China Medical University, No. 36 Sanhao Street, Heping District, Shenyang, Liaoning, 110004, P. R. China

\*Correspondence: [hongzhang@cmu.edu.cn](mailto:hongzhang@cmu.edu.cn) (Hong Zhang)

DOI: [10.31083/j.jin.2020.03.1238](https://doi.org/10.31083/j.jin.2020.03.1238)

This is an open access article under the CC BY-NC 4.0 license (<https://creativecommons.org/licenses/by-nc/4.0/>).

Transsynaptic degeneration in the cerebellum and brainstem may give rise to a rare neurological condition with various clinical manifestations, namely hypertrophic olivary degeneration. The classical manifestations of hypertrophic olivary degeneration comprise myoclonus, palatal tremor, ataxia, and ocular symptoms. Any lesions interrupting the dentate-rubro-olivary pathway, referred to as the anatomic Guillain-Mollaret triangle, contribute to the broad aetiologies of hypertrophic olivary degeneration. The clinical diagnosis depends primarily on the associated symptoms and the characteristic magnetic resonance imaging findings. Concerning treatment and prognosis, there are no widely accepted guidelines. Here, we identified 11 cases of hypertrophic olivary degeneration secondary to brainstem infarction from 1964 to the present. Combined with two of our cases, the clinical and imaging findings of 13 patients with hypertrophic olivary degeneration secondary to brainstem infarction were studied. A meta-analysis of case studies gives the correlation coefficient between infarction location and time to develop hypertrophic olivary degeneration as 0.217 ( $P = 0.393$ ,  $P > 0.05$ ). At the significance level of  $P < 0.05$ , there was no significant correlation between infarction location and time to develop hypertrophic olivary degeneration. The  $\chi^2$  between infarction location and magnetic resonance imaging findings of hypertrophic olivary degeneration was 8.750 ( $P = 0.364$ ,  $P > 0.05$ ). At the significance level of  $P < 0.05$ , there was no significant correlation between infarction location and magnetic resonance imaging findings of hypertrophic olivary degeneration. Conclusion based on the analysis of available data suggests that when newly developed or progressive worsening motor symptoms are presented in patients with previous brainstem infarction, a diagnosis of hypertrophic olivary degeneration should be investigated.

## Keywords

Hypertrophic olivary degeneration; brainstem; Guillain-Mollaret triangle; inferior olive nucleus; magnetic resonance imaging; neurological dysfunction

## 1. Introduction

Hypertrophic olivary degeneration (HOD) is a rare neuronal degenerative condition involving the inferior olivary nucleus (ION) (Sen et al., 2014). It usually results from a lesion along the dentate-rubro-olivary pathway, referred to as the Guillain-Mollaret triangle (GMT) (Yun et al., 2013). The GMT consists of the dentate nucleus in the cerebellum, the contralateral ION in the medulla oblongata, and the contralateral red nucleus at the level of the midbrain (Menendez et al., 2014). HOD is an unusual entity, as degeneration is accompanied by hypertrophy rather than the more commonly encountered atrophy (Sen et al., 2014). Histologically, the characteristics of HOD are glial demyelination, proliferation, neuronal vacuolation, and shrinkage (Meoded et al., 2013).

Hemorrhagic lesions (Wein et al., 2015), ischemic lesions (Sabat et al., 2016), and neurosurgical intervention of a brain tumor (Shinohara et al., 2013) involving the GMT are common causes of HOD. Moreover, HOD has been reported in head trauma, subarachnoid hemorrhage (Hayashi et al., 2014), and a few mitochondrial disorders (Bindu et al., 2014) such as the Leigh syndrome (Sonam et al., 2014). Studies have reported that an intact dentate-rubro-olivary pathway has been detected in a minority of patients with HOD (Van Eetvelde et al., 2016). Additionally, HOD can also be an occasional imaging finding in some asymptomatic patients, for which the underlying mechanism remains unclear and requires further research (Van Eetvelde et al., 2016). We present magnetic resonance imaging and clinical findings for two patients with HOD secondary to brainstem infarction, as well as a meta-analysis of 11 cases of HOD secondary to brainstem infarction from 1964 to the present in the literature.

## 2. Case reports

### 2.1 Case report 1

A 67-year-old woman presented with ataxia. 5 months before hospital admission, she had experienced a loss of consciousness, as well as urinary and fecal incontinence, and was diagnosed with acute infarction of the medulla oblongata. After a week of treatment, she had residual gait unsteadiness. Neurological examination showed a positive Romberg's sign and abnormal heel-to-shin and finger-to-nose results. Additionally, there was bilateral vertical nystagmus with an upward gaze. The remaining neurological

symptoms were unremarkable. On her postinfarction cranial magnetic resonance imaging (MRI) examination at 5 months, slight enlargement and prominent T2 hyperintensity were observed for both IONs (Fig. 1). A diagnosis of HOD was made based on clinical manifestations and the results of imaging examinations. She received symptomatic therapy, which included aspirin, statin, and neuroprotective drugs, for about one week without any apparent substantial symptom alleviation. At the 4-year follow-up, she reported aggravation of the unsteady gait. She complained that she could not stand by herself because of poor balance.

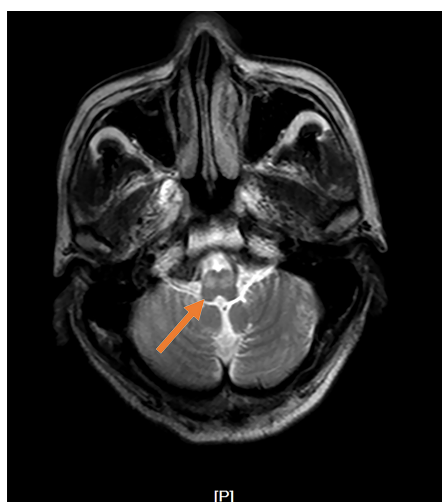

**Fig. 1.** Increased signal intensity and enlargement of the bilateral inferior olivary nuclei (ION) (yellow arrow) resulting from brainstem infarction.

## 2.2 Case report 2

A 61-year-old man presented with ataxia, slurred speech, diplopia, and choking without any triggers, had a previous episode of these symptoms 7 months before hospital admission when he was diagnosed with an acute infarction of the pons and had residual unstable gait. Neurological examination revealed slurred speech, diplopia, and abnormal finger-to-nose, heel-to-shin, and Romberg's sign test results. The remaining neurological signs were unremarkable. In a follow-up, MRI examination performed 7 months after the infarction, enlarged, and remarkable T2 hyperintense bilateral olives were observed (Fig. 2). Combined with the classical MRI findings and symptoms, a diagnosis of HOD was made. He received aspirin, statin, and neuroprotective drugs for about 8 days, without apparent substantial symptom alleviation. The patient reported no obvious symptom alterations and no appearance of new manifestations at the 1-year follow-up.

## 3. A meta-analysis of case studies

We conducted a meta-analysis of case studies of HOD after brainstem infarction and included cases reported from 1964 to the present. The meta-analysis of case studies were performed utilizing NCBI-PubMed using as keywords "hypertrophic olivary degeneration." We also reviewed the bibliography of the selected articles. As shown in Table 1, of the 13 reported cases of brainstem infarction followed by HOD, 7 (53.8%) were male, 6 (46.2%)

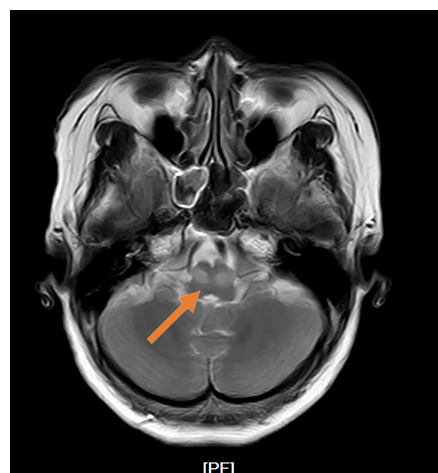

**Fig. 2.** Bilateral hypertrophic olivary degeneration and increased signal intensity (yellow arrow) secondary to brainstem infarction on the T2-weighted sequence on magnetic resonance imaging (MRI).

were female, the pons was involved in 9 cases (69.2%), bilateral olivary nuclei were implicated in 8 cases (61.5%), 4 cases (30.8%) were unilateral, 1 case was not reported. Ataxia (7 cases, 53.8%) was the most frequently observed clinical manifestation, followed by palatal myoclonus (5 cases, 38.5%) and ophthalmoplegia (5 cases, 38.5%), the next was nystagmus (4 cases, 30.8%). The time to develop HOD varied from several months to several years, the median of which was 4.5 months. There was little literature mentioned treatment and prognosis, and currently, there were no specific drugs for HOD with poor prognosis.

As shown in Table 2, regarding infarction location and time to develop HOD, we performed Spearman's correlation analysis, and the results show that the correlation coefficient between infarction location and time to develop HOD was  $-0.217$  ( $P = 0.393$ ,  $P > 0.05$ ). At the significance level of  $P < 0.05$ , there was no significant correlation found between infarction location and time to develop HOD. Regarding the infarction location and MRI findings of HOD, we performed Chi-Square analysis. As shown in Table 3 and Table 4,  $\chi^2 = 8.750$  ( $P = 0.364$ ,  $P > 0.05$ ). At the significance level of  $P < 0.05$ , there was no significant correlation between infarction location and MRI findings of HOD.

## 4. Clinical characteristics

### 4.1 Gender predominance and location

As shown in Table 1, of the 13 reported cases, 7 (53.8%) were male, 6 (46.2%) were female, no apparent gender differences were observed. Bilateral olivary nuclei were implicated in 8 cases (61.5%), and 4 cases (30.8%) were unilateral, which is in line with the available literature that a bilateral process was the most common presentation of the HOD (Carr et al., 2015). In Table 1, there were 8 patients with bilateral HOD, of whom 5 were female, and 3 were male. While according to literature, bilateral HOD was more frequently observed in males (Konno et al., 2016).

### 4.2 Symptoms

HOD patients usually present with Holmes' tremor, palatal myoclonus, and ocular myoclonus (Sen et al., 2014). Holmes' tremor is defined as a slow (2-5 Hz) rest and intentional tremor (and pos-

**Table 1. Case series of Hypertrophic Olivary Degeneration Secondary to Brainstem Infarction.**

Case	Age	Sex	Etiology/location	Time to Develop HOD (month)	MRI findings	Symptoms	Treatment	Prognosis
Case 1	60	F	Infarction/Pons	12	B	Tremor; Hemiparesis	Symptomatic therapeutic	Poor
Case 2	43	F	Infarction/Pons	4	L	Palatal Myoclonus	-	-
Case 3	69	F	Infarction/Midbrain	4	B	Ataxia; Ophthalmoplegia; Head tremor; Holmes' tremor	Levodopa	Poor
Case 4	40	M	Infarction/Pons and Midbrain	4	-	Palatal Myoclonus; Quadriplegia	-	-
Case 5	60	M	Infarction/Midbrain	3	B	Palatal Myoclonus; Head tremor	-	-
Case 6	59	M	Infarction/Left red nucleus	84	L	Ataxia; Ophthalmoplegia; Nystagmus	-	-
Case 7	77	F	Infarction/Pons	24	B	Palatal Myoclonus	-	-
Case 8	50	M	Infarction/Pons and Midbrain	3	B	Ataxia	-	-
Case 9	59	M	Infarction/Pons	9	R	Ataxia; Palatal Myoclonus; Nystagmus; Hemiparesis	-	-
Case 10	50	M	Infarction/Pons	-	R	Ataxia; Tremor	-	-
Case 11	39	F	Infarction/Pons and Midbrain	1	B	Ophthalmoplegia; Nystagmus	-	-
Current study	67	F	Infarction/Medulla Oblongata	5	B	Ataxia; Ophthalmoplegia; Nystagmus	Aspirin; Statin	Poor
Current study	61	M	Infarction/Pons	7	B	Ataxia; Ophthalmoplegia	Aspirin; Statin; Neuroprotective drugs	Poor

F: Female; M: Male; HOD: hypertrophic olivary degeneration; B: bilateral; L: left; R: right; Case 1 (Sen et al., 2014); Case 2 (Van Eetvelde et al., 2016); Case 3 (Cosentino et al., 2016); Case 4 (Venkatesh et al., 2017); Case 5 (Zhou et al., 2017); Case 6 (Smets et al., 2017); Case 7 (Santos et al., 2015); Case 8 (Lai et al., 2018); Case 9 (Bruno and Wooten, 2012); Case 10 (Choh et al., 2009); Case 11 (Gerace et al., 2006).

sible postural tremor) (Sen et al., 2014). The rhythmic involuntary movements of the oropharynx are the characteristic feature of palatal myoclonus, which is frequently attributed to the contractions of the levator veli palatini muscle, and the facial, tongue and larynx muscles are occasionally involved (Van Eetvelde et al., 2016; Wein et al., 2015). Palatal myoclonus is the common manifestation of HOD, while myoclonus is not fundamental to confirm a diagnosis of HOD (Hirano et al., 2015). Additional clinical presentations of HOD vary from progressive ataxia to tremors of additional muscles such as the neck, facial, trunk, pharyngeal, and muscles of the extremities (Meoded et al., 2013). According to Table 1, ataxia was the most frequently observed clinical manifestation in patients with HOD secondary to brainstem infarction, followed by palatal myoclonus and ophthalmoplegia, and the next was nystagmus.

#### 4.3 Diagnosis and differential diagnosis

MRI is an essential tool for diagnosing HOD (Cosentino et al., 2016). Diffusion tensor imaging and MR fiber tractography can detect disruptions in the GMT pathways when changes with conventional MRI are equivocal (Sarawagi and Murugesan, 2015). The absence of diffusion restriction, contrast enhancement, and the spatial confinement of the lesion in the vicinity of the ION

were valuable contributors to the accurate radiological diagnosis (Van Eetvelde et al., 2016). Inflammatory processes (tuberculosis, encephalitis or sarcoidosis), amyotrophic lateral sclerosis, neoplasia, Wallerian degeneration, adrenoleukodystrophy, and demyelination should be taken into account in the differential diagnosis of HOD (Van Eetvelde et al., 2016).

#### 4.4 Treatment and prognosis

Currently, symptomatic treatment is the commonly accepted treatment method with varying results (Orman et al., 2014). Unfortunately, the symptoms of HOD are refractory, and patients usually show an inadequate response to the symptomatic therapeutic approaches, reporting little substantial symptom alleviation (Van Eetvelde et al., 2016). According to Table 1, in general, the prognosis of patients with HOD is poor.

### 5. Discussion

For our patients, ataxia was the shared and main symptom, and neurological examination revealed a positive Romberg's sign and abnormal finger-to-nose and heel-to-shin results, which is consistent with Table 1 that ataxia was the most frequently observed manifestation. It is worth pointing out that given the high recurrence rate of infarction and the low incidence of HOD, the symptoms

**Table 2. Spearman's correlation between infraction location and Time to Develop HOD.**

		Infraction location	Time to Develop HOD
Spearman's correlation	Infraction location	Correlation Coefficient	1
		Significance (2-tailed)	-0.217
		Number of Valid Cases	0.393
	Time to Develop HOD	Correlation Coefficient	13
		Significance (2-tailed)	-0.217
		Number of Valid Cases	0.393

**Table 3. Crosstabulation of Chi-Square analysis between Infraction location and MRI findings of HOD.**

		MRI findings of HOD			Total
		Bilateral	Left	Right	
Infraction location	Pons	3	1	2	6
	Midbrain	2	0	0	2
	Pons and Midbrain	2	0	0	2
	Left red nucleus	0	1	0	1
	Medulla Oblongata	1	0	0	1
Total		8	2	2	12

**Table 4. Chi-Square Tests of Infraction location and MRI findings of HOD.**

	value	df	Asymptotic Significance (2-sided)
Pearson Chi-Square	8.75	8	0.364
Likelihood Ratio	8.685	8	0.37
Linear-by-Linear Association	0.92	1	0.337
Number of Valid Cases	12		

such as ataxia reported by patients may be easily confused with the recurrence of infarction, especially when the common manifestations of HOD such as Holmes' tremor, palatal myoclonus, and ocular myoclonus are not included in the chief complaint. It is of great importance to pay attention to the inferior olivary nucleus when there are no other lesions found in MRI.

For our patients, the time to develop HOD was 5 and 7 months, respectively. Based on the medical history, laboratory tests, cerebrospinal fluid tests, and MRI findings, we ruled out the possibility of other disorders. Combined with the classical MRI findings and symptoms, a diagnosis of HOD was made. Our patients received aspirin, statin, and neuroprotective drugs for about a week without apparent substantial alleviation. The patient of case 1 reported aggravation of the unsteady gait at the 4-year follow-up. In contrast, the patient of case 2 reported no apparent symptom alterations and no appearance of new manifestations at the 1-year follow-up. It is possible that the progression of symptoms is a long and gradual progress, and 1 year is not enough time for our patients to experience apparent changes in symptoms. Alternatively, any alterations in symptoms may have been too subtle.

## 6. Conclusions

When newly developed or progressive worsening motor symptoms are presented in patients with previous brainstem infarction,

a diagnosis of HOD should be considered. The clinical diagnosis depends primarily on the associated symptoms and the characteristic MRI findings. Furthermore, there was no significant correlation between infraction location and time to develop HOD. Moreover, there was no significant correlation between infraction location and MRI findings of HOD. Based on the knowledge that the symptoms of HOD are refractory, and there is no effective targeted therapy to date, we believe that new specific treatments are necessary for a satisfactory prognosis.

## Author contributions

Yi-Lin Wang reported the case and drafted the manuscript; Yan Gao, Ping-Ping He, Jiang-Ning Yin, Ruo-Fei Dong, Xin Li, and Yu Fu reviewed the relevant literature; Hong Zhang reviewed the literature and revised the manuscript. All authors contributed to editorial changes in the manuscript. All authors read and approved the final manuscript.

## Ethics approval and consent to participate

This study was approved by the Ethics Committee of China Medical University. Written informed consent for publication of case details and pictures was obtained from each patient.

## Acknowledgments

Thanks to all the peer reviewers and editors for their opinions and suggestions. The authors acknowledge support from Shenyang Science and Technology Project (Project No. 18014482) and 345 Talent Project of Shengjing Hospital of China Medical University.

## Conflict of Interest

The authors declare no conflict of interest.

Submitted: November 15, 2019

Revised: April 17, 2020

Accepted: April 24, 2020

Published: September 30, 2020

## References

- Bindu, P. S., Taly, A. B., Sonam, K., Govindaraju, C., Arvinda, H. R., Gayathri, N., Bharath, M. M., Ranjith, D., Nagappa, M., Sinha, S. Khan, N. A. and Thangaraj, K. (2014) Bilateral hypertrophic olivary nucleus degeneration on magnetic resonance imaging in children with Leigh and Leigh-like syndrome. *The British Journal of Radiology* **87**, 20130478.
- Bruno, M. K. and Wooten, G. F. (2012) Hypertrophic olivary degeneration. *Archives of Neurology* **69**, 274-275.
- Carr, C. M., Hunt, C. H., Kaufmann, T. J., Kotsenas, A. L., Krecke, K. N. and Wood, C. P. (2015) Frequency of bilateral hypertrophic olivary degeneration in a large retrospective cohort. *Journal of Neuroimaging* **25**, 289-295.
- Choh, N. A., Choh, S. A. and Jehangir, M. (2009) Hypertrophic olivary degeneration: the forgotten triangle of Guillain and Mollaret. *Neurology India* **57**, 507-5099.
- Cosentino, C., Velez, M., Nunez, Y., Palomino, H., Quispe, D., Flores, M. and Torres, L. (2016) Bilateral hypertrophic olivary degeneration and holmes tremor without palatal tremor: An unusual association. *Tremor and Other Hyperkinetic Movements* **6**, 400.
- Gerace, C., Fele, M. R., Luna, R. and Piazza, G. (2006) Neurological picture. Bilateral hypertrophic olivary degeneration. *Journal of Neurology, Neurosurgery, and Psychiatry* **77**, 73.
- Hayashi, T., Kigawa, H. and Tanahashi, N. (2014) Hypertrophic olivary degeneration after traumatic subarachnoid hemorrhage. *Internal Medicine* **53**, 1453-1454.
- Hirano, M., Hatzoglou, V., Karimi, S. and Young, R. J. (2015) Hypertrophic olivary degeneration resulting from posterior fossa masses and their treatments. *Clinical Imaging* **39**, 787-790.
- Konno, T., Broderick, D. F., Tacik, P., Caviness, J. N. and Wszolek, Z. K. (2016) Hypertrophic olivary degeneration: A clinico-radiologic study. *Parkinsonism & Related Disorders* **28**, 36-40.
- Lai, Q., Zheng, C., Zhang, R., Liu, X., Li, Y. and Xu, Q. (2018) MRI and tractography in hypertrophic olivary degeneration. *Canadian Journal of Neurological Sciences* **45**, 332-333.
- Menendez, D. F., Cury, R. G., Barbosa, E. R., Teixeira, M. J. and Fonoff, E. T. (2014) Hypertrophic olivary degeneration and holmes' tremor secondary to bleeding of cavernous malformation in the midbrain. *Tremor and Other Hyperkinetic Movements* **4**, 264.
- Meoded, A., Poretti, A., Ilica, A. T., Perez, R., Jallo, G., Burger, P. C., Huisman, T. A. and Izbudak, I. (2013) Diffusion tensor imaging in a child with hypertrophic olivary degeneration. *The Cerebellum* **12**, 469-474.
- Orman, G., Bosemani, T., Jallo, G. I., Huisman, T. A. and Poretti, A. (2014) Hypertrophic olivary degeneration in a child following mid-brain tumor resection: longitudinal diffusion tensor imaging studies. *Journal of Neurosurgery: Pediatrics* **13**, 408-413.
- Sabat, S., Mannering, N. and Agarwal, A. (2016) Hypertrophic olivary degeneration: Case series and review of literature. *Journal of the Neurological Sciences* **370**, 180-186.
- Santos, A. F., Rocha, S., Varanda, S., Pinho, J., Rodrigues, M., Ramalho Fontes, J., Soares-Fernandes, J. and Ferreira, C. (2015) Hypertrophic olivary degeneration and cerebrovascular disease: movement in a triangle. *Journal of Stroke & Cerebrovascular Diseases* **24**, e59-e60.
- Sarawagi, R. and Murugesan, A. (2015) Hypertrophic olivary degeneration - a report of two cases. *Journal of Clinical Imaging Science* **5**, 8.
- Sen, D., Gulati, Y. S., Malik, V., Mohimen, A., Sibi, E. and Reddy, D. C. (2014) MRI and MR tractography in bilateral hypertrophic olivary degeneration. *Indian Journal of Radiology and Imaging* **24**, 401-405.
- Shinohara, Y., Kinoshita, T., Kinoshita, F., Kaminou, T., Watanabe, T. and Ogawa, T. (2013) Hypertrophic olivary degeneration after surgical resection of brain tumors. *Acta Radiologica* **54**, 462-466.
- Smets, G., Lambert, J., Tijssen, M., Mai, C., Decramer, T., Vandenberghe, W., Van Loon, J. and Demaerel, P. (2017) The dentato-rubro-olivary pathway revisited: New MR imaging observations regarding hypertrophic olivary degeneration. *Clinical Anatomy* **30**, 543-549.
- Sonam, K., Khan, N. A., Bindu, P. S., Taly, A. B., Gayathri, N., M. Bharath, M., Govindaraju, C., Arvinda, H. R., Nagappa, M., Sinha, S. and Thangaraj, K. (2014) Clinical and magnetic resonance imaging findings in patients with Leigh syndrome and SURF1 mutations. *Brain & Development* **36**, 807-812.
- Van Eetvelde, R., Lemmerling, M., Backaert, T., Favoreel, N., Geerts, B., Sommeling, C., Hemelsoet, D. and Dekeyser, S. (2016) Imaging features of hypertrophic olivary degeneration. *Journal of the Belgian Society of Radiology* **100**, 71.
- Venkatesh, M., Prasad, V. R. S., Basha, S. U. and Priya, G. H. J. (2017) Teaching neuroImages: Bilateral hypertrophic olivary degeneration following posterior circulation stroke. *Neurology* **89**, e224-e225.
- Wein, S., Yan, B. and Gaillard, F. (2015) Hypertrophic olivary degeneration secondary to pontine haemorrhage. *Journal of Clinical Neuroscience* **22**, 1213-1214.
- Yun, J. H., Ahn, J. S., Park, J. C., Kwon, D. H., Kwun, B. D. and Kim, C. J. (2013) Hypertrophic olivary degeneration following surgical resection or gamma knife radiosurgery of brainstem cavernous malformations: an 11-case series and a review of literature. *Acta Neurochirurgica* **155**, 469-476.
- Zhou, C., He, Y., Chao, Z., Zhu, Y., Wang, P., Wang, X., Liu, S., Han, W. and Wang, J. (2017) Werneck commissure syndrome secondary to bilateral caudal paramedian midbrain infarction presenting with a unique "heart or v" appearance sign: Case report and review of the literature. *Frontiers in Neurology* **8**, 376.